Aritmiák-gyakorlás

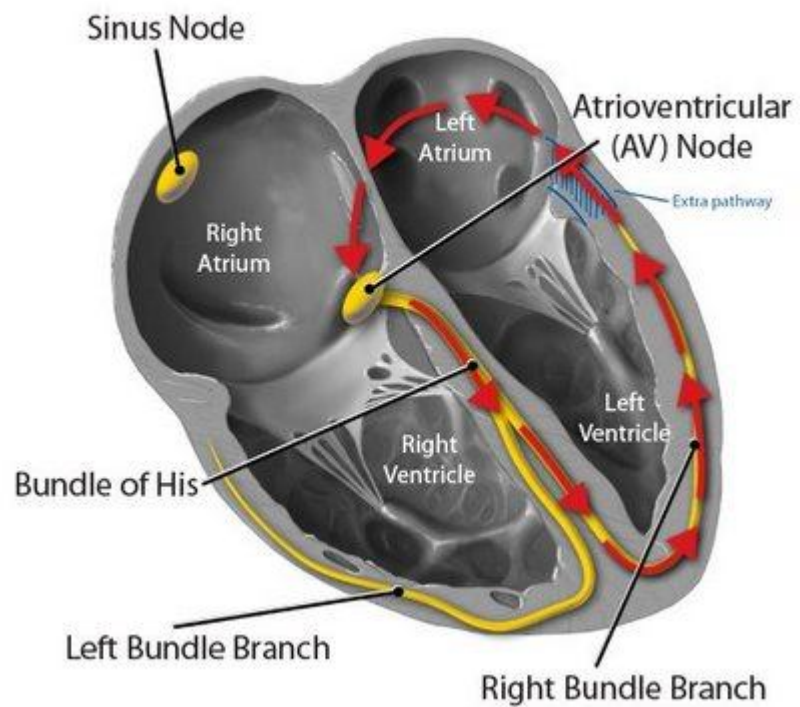

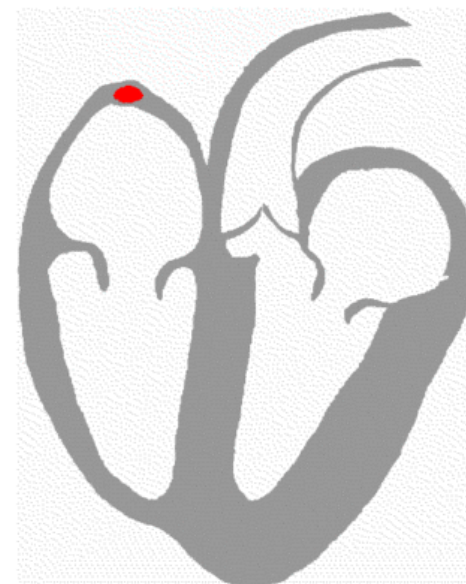

AMI ECG, ANATOMY AND PATHOLOGY

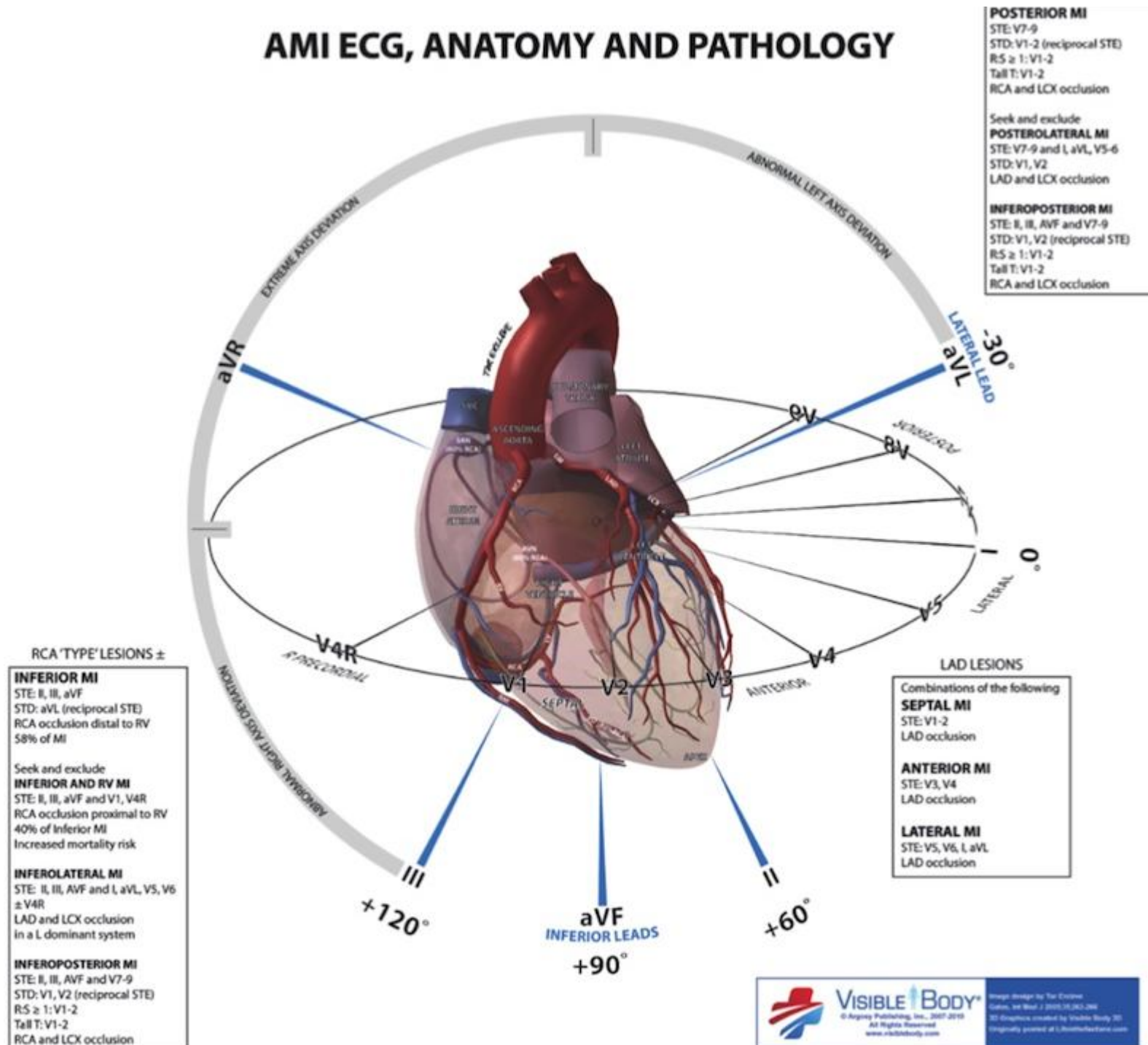

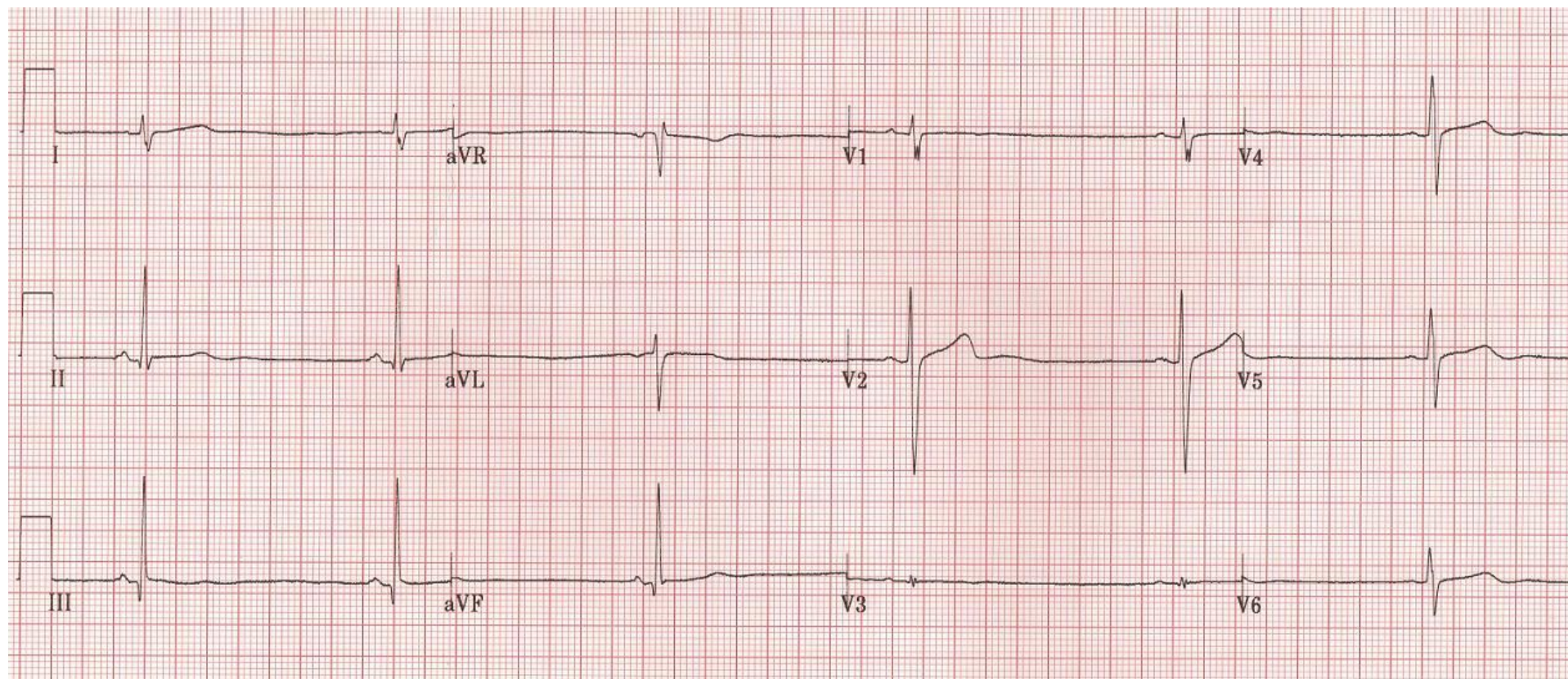

Sinus brady

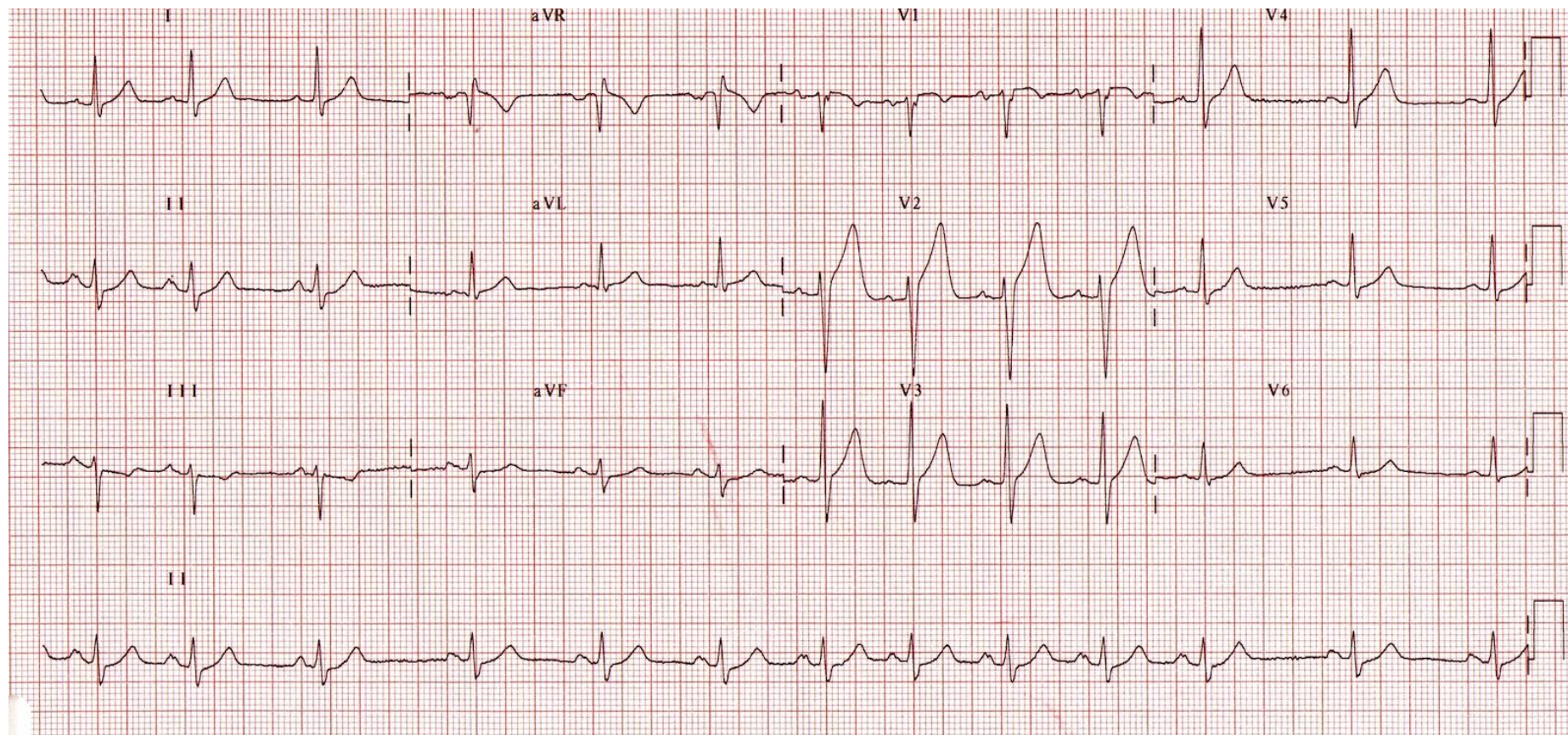

Légzési arrhythmia



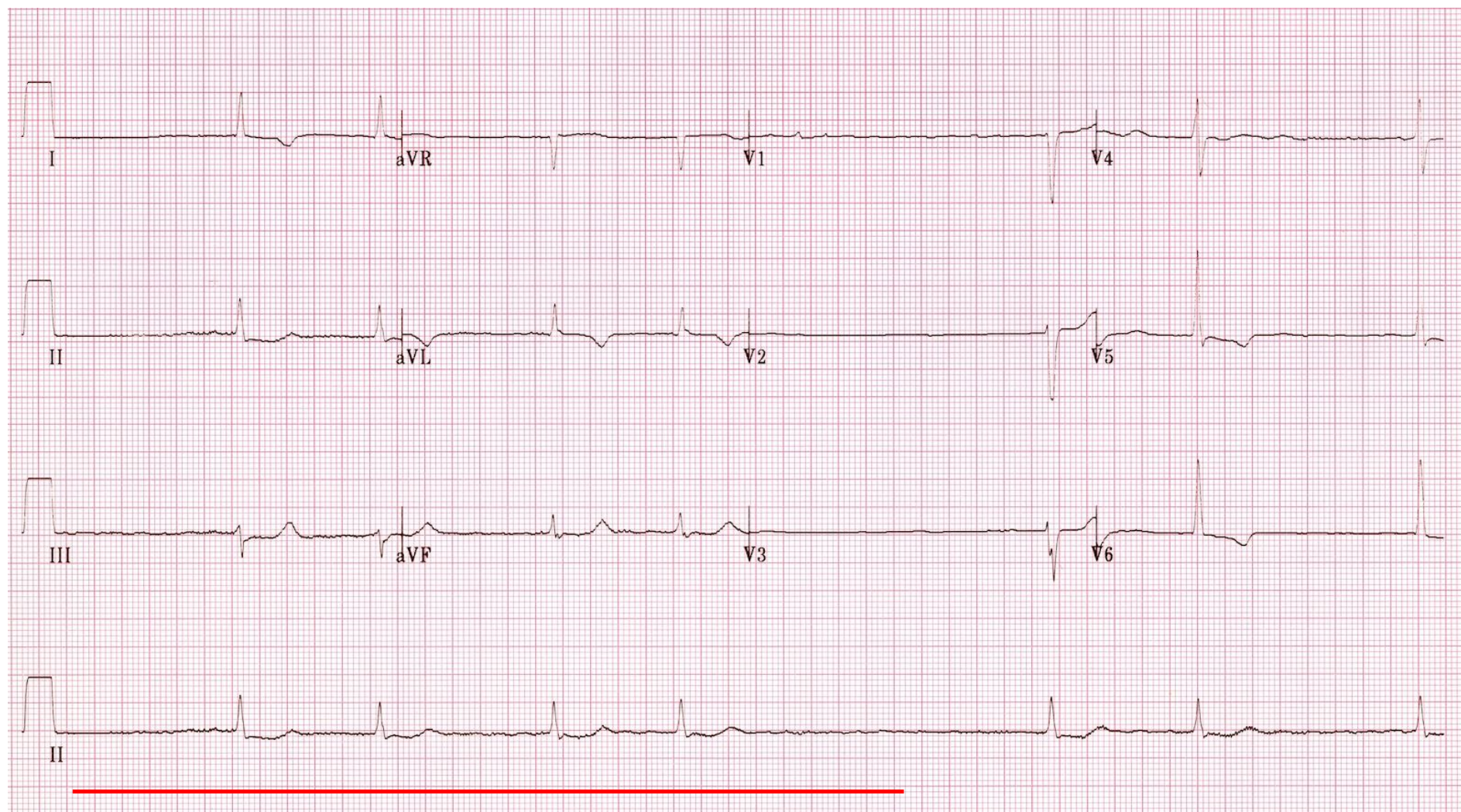

6 sec

pitvarfibrilláció- bradycaria



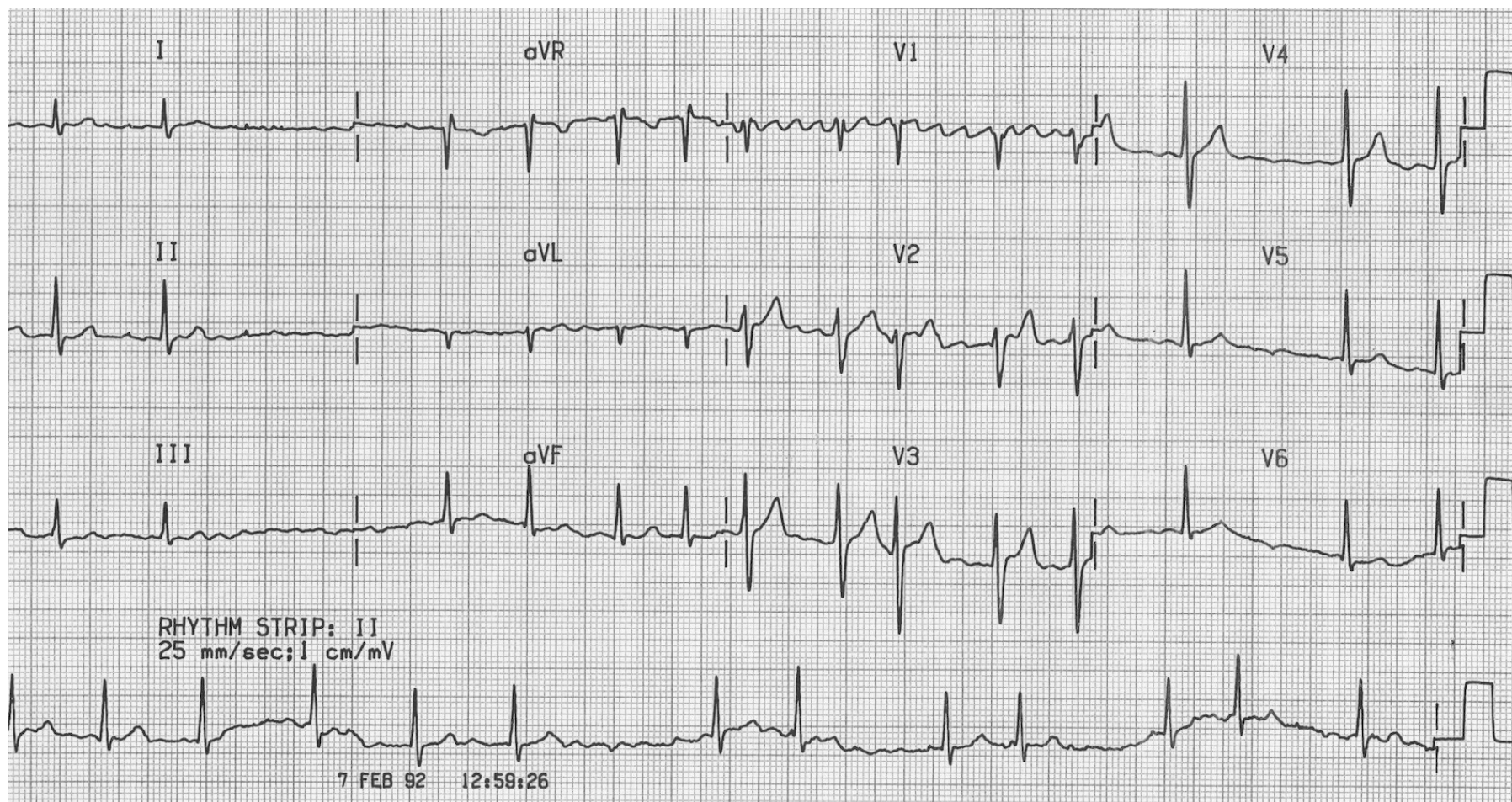

6 sec

AF- kp normál kamrai freki

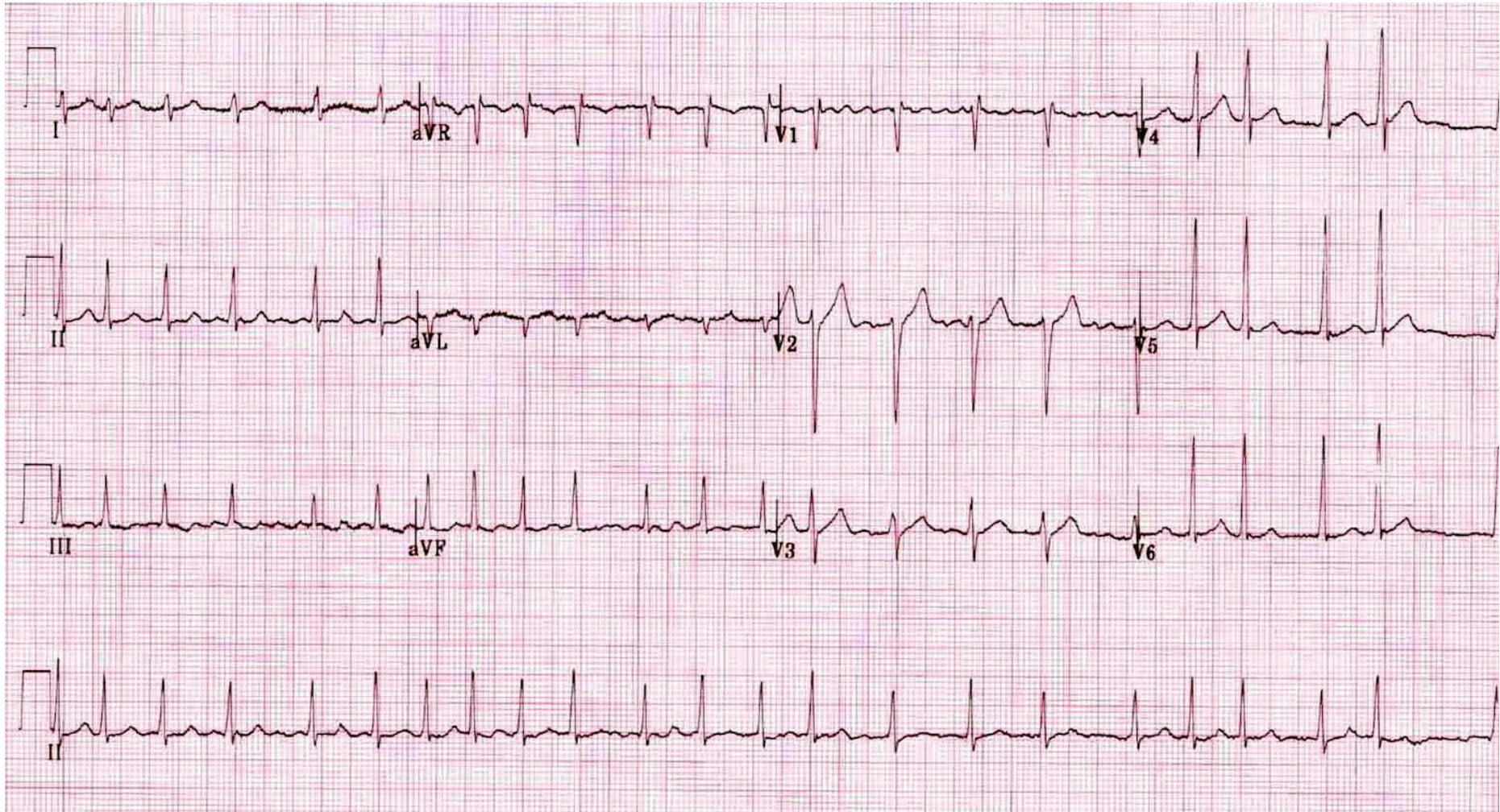

6 sec

AF-tachycard kamrai freki



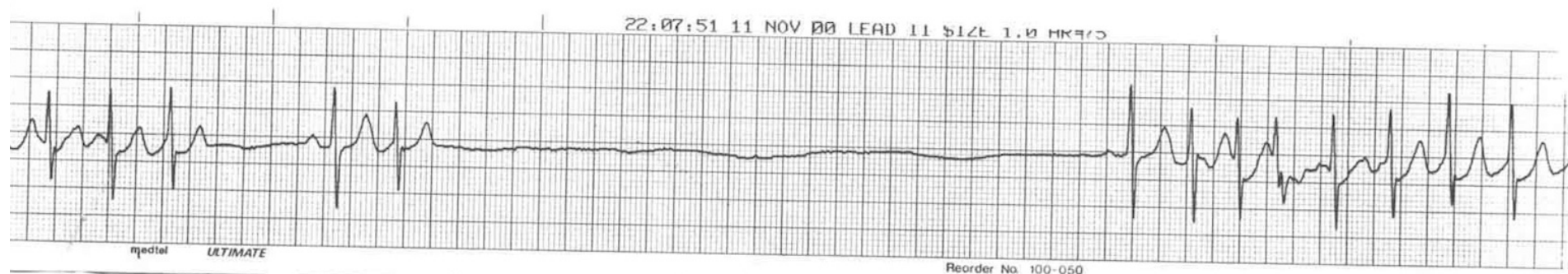

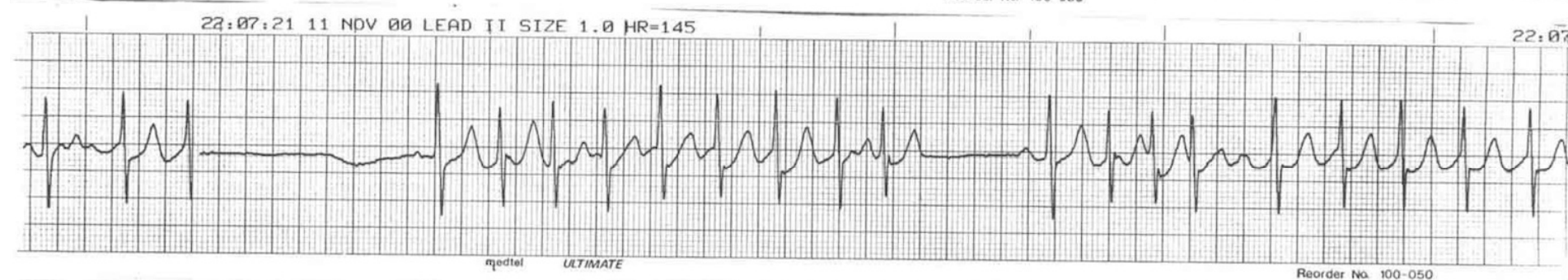

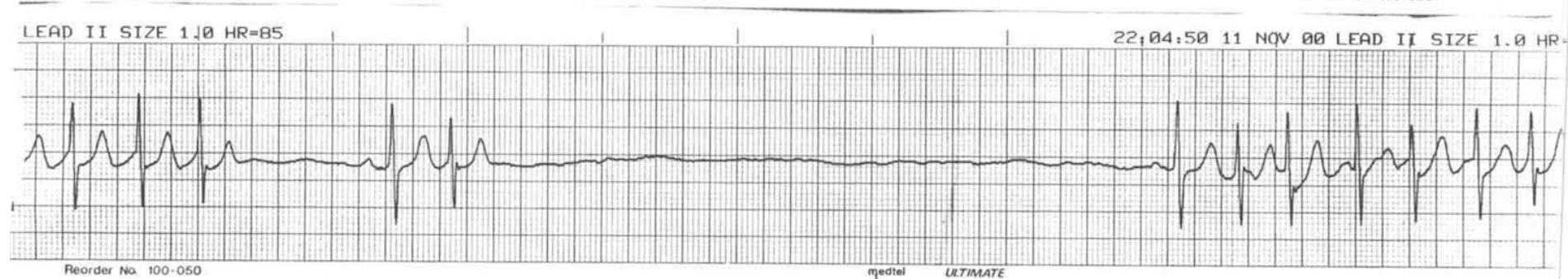

SSS



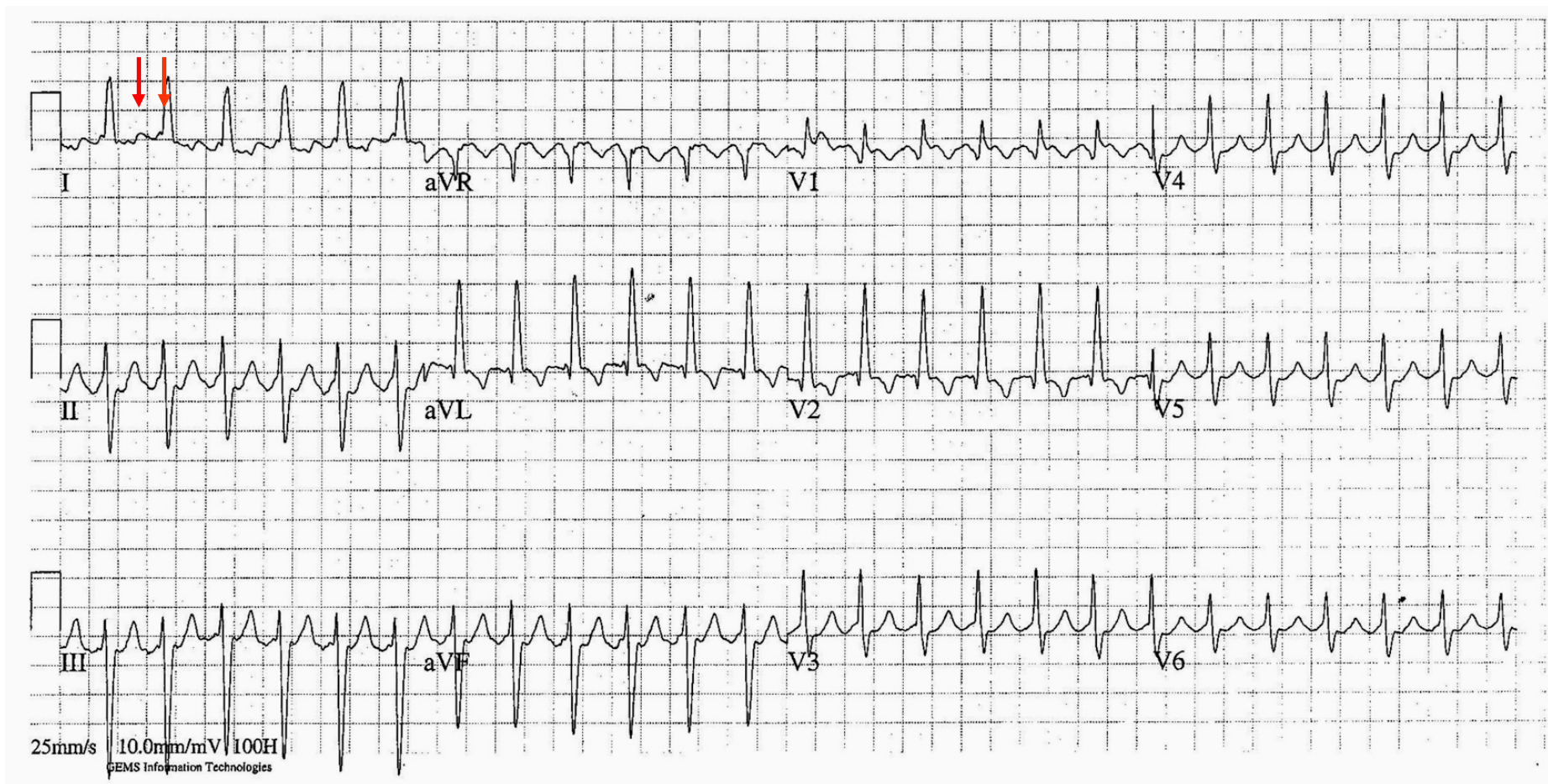

pitvari flutter- 2:1



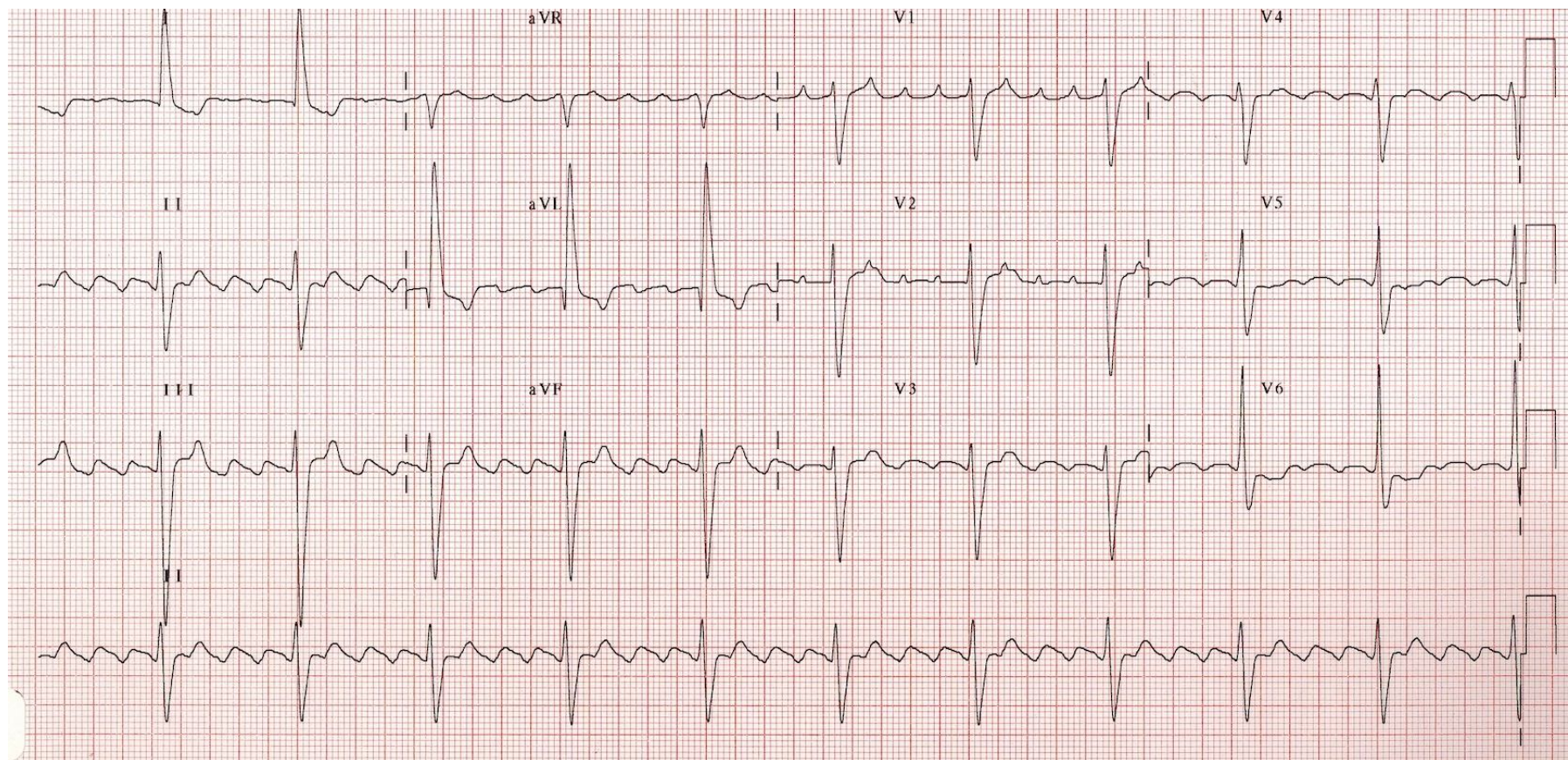

pitvari flutter- 4:1

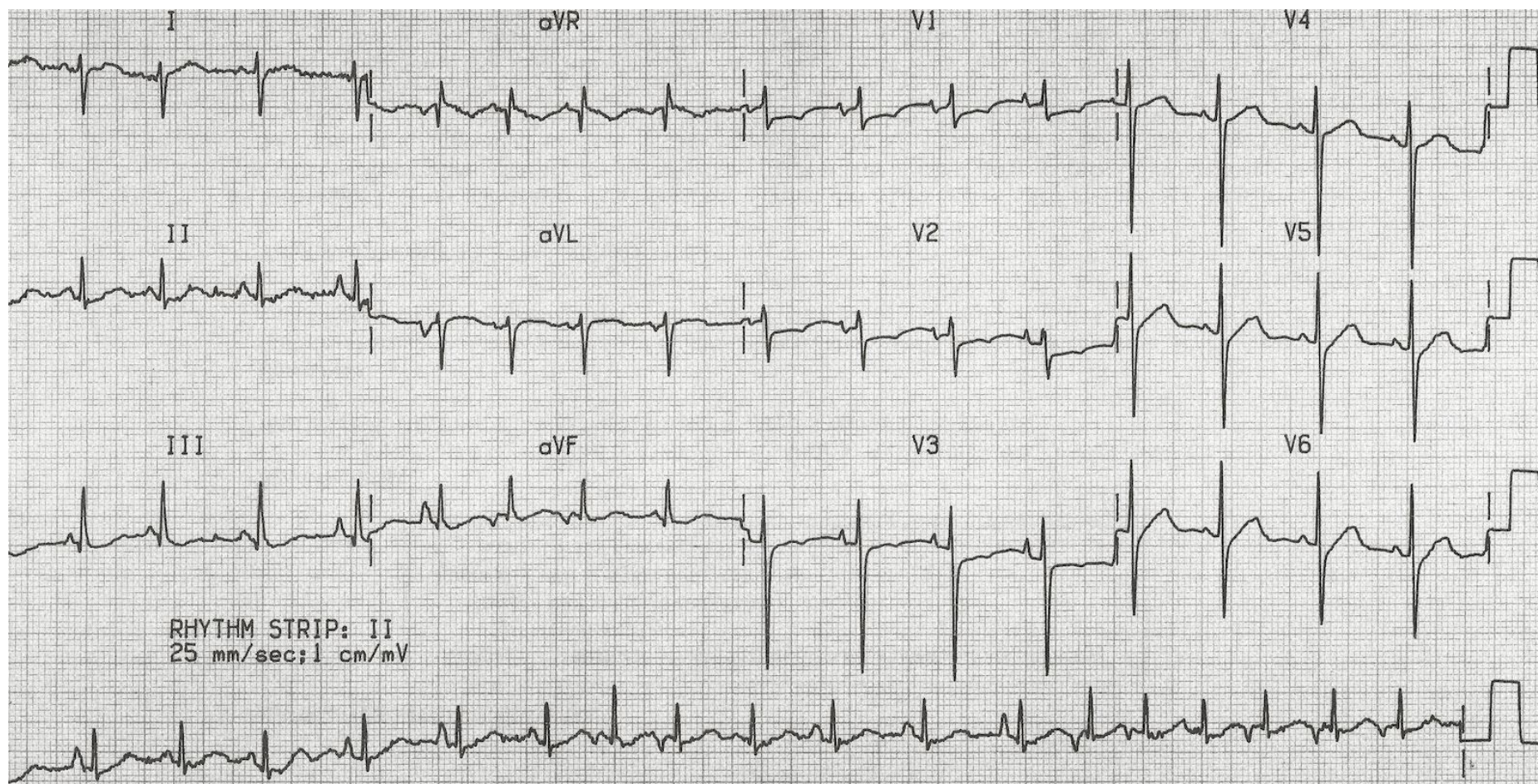

MAT- multifokális pitvari tachy



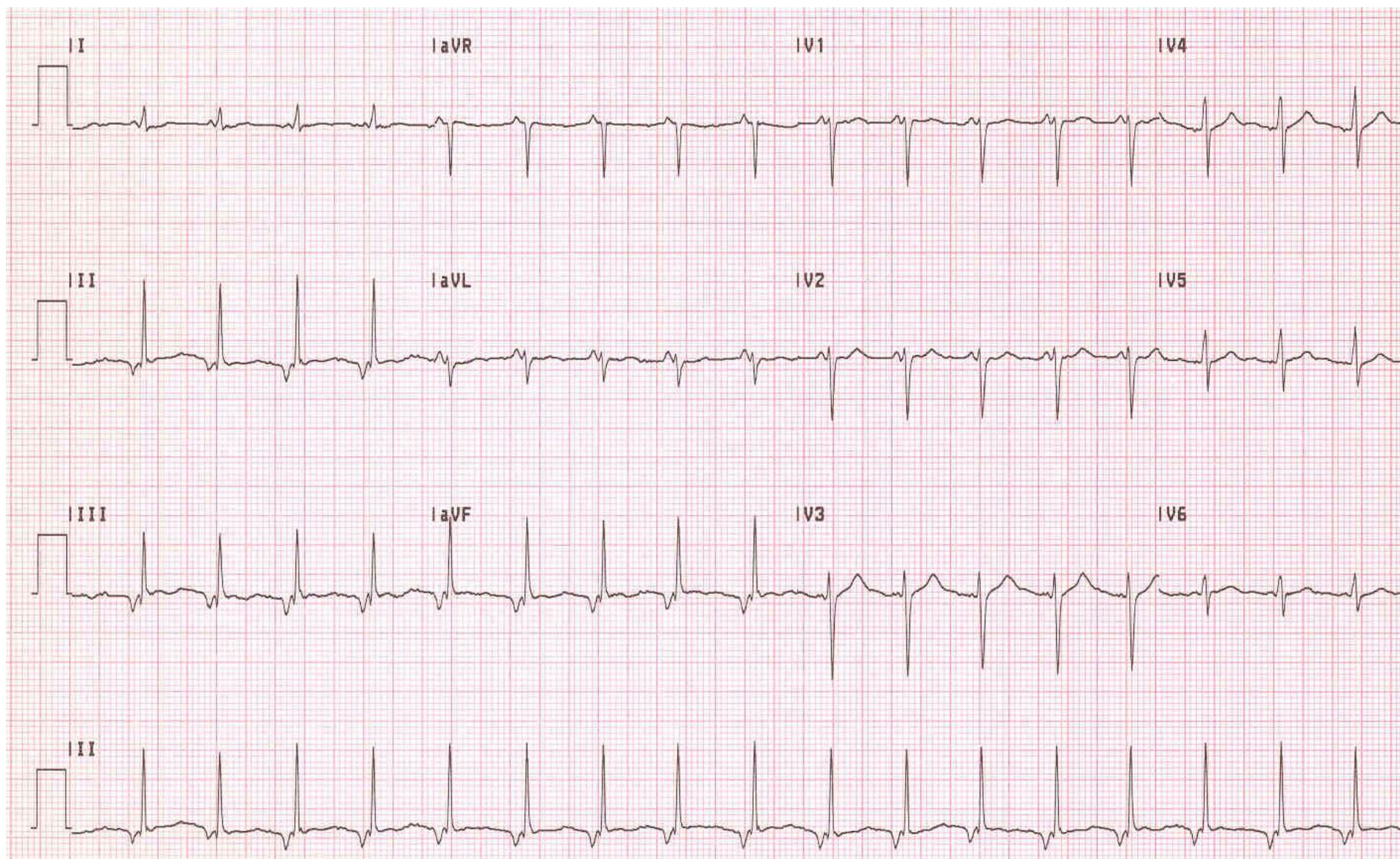

AV-junkcionális tachy (supranodális)

AVNRT

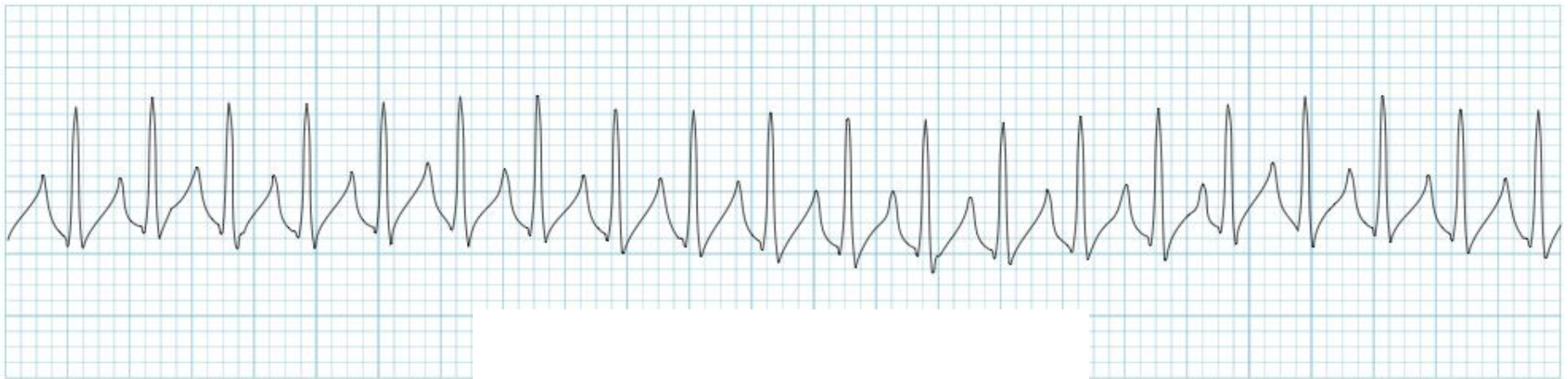

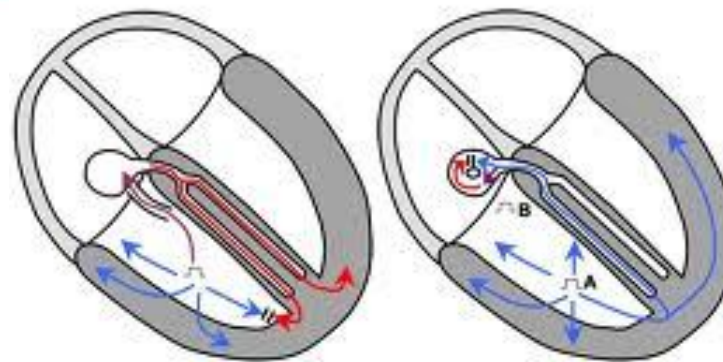

AVRT

AVNRT

Kent-köteg, WPW-sy (A és B)

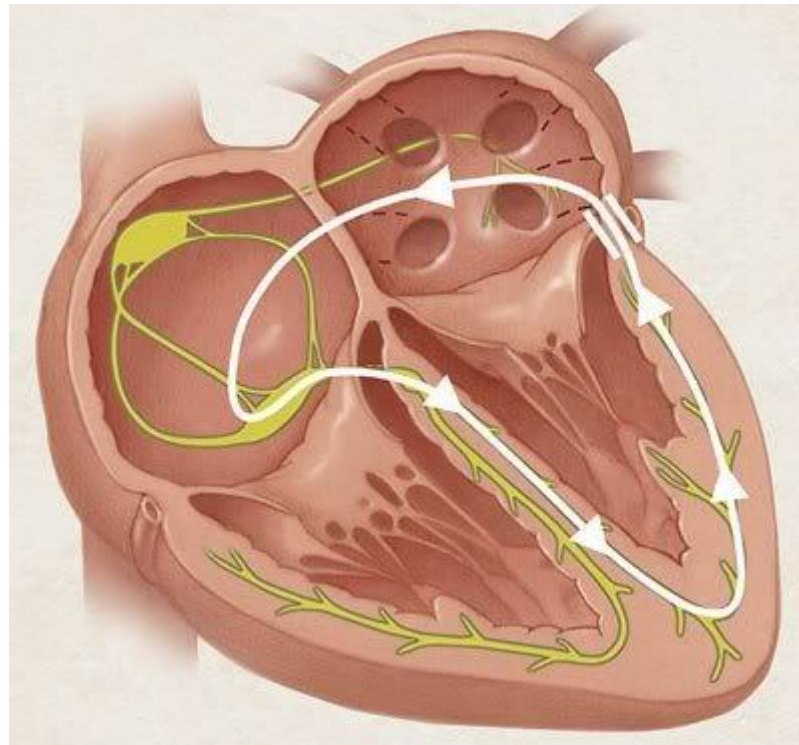

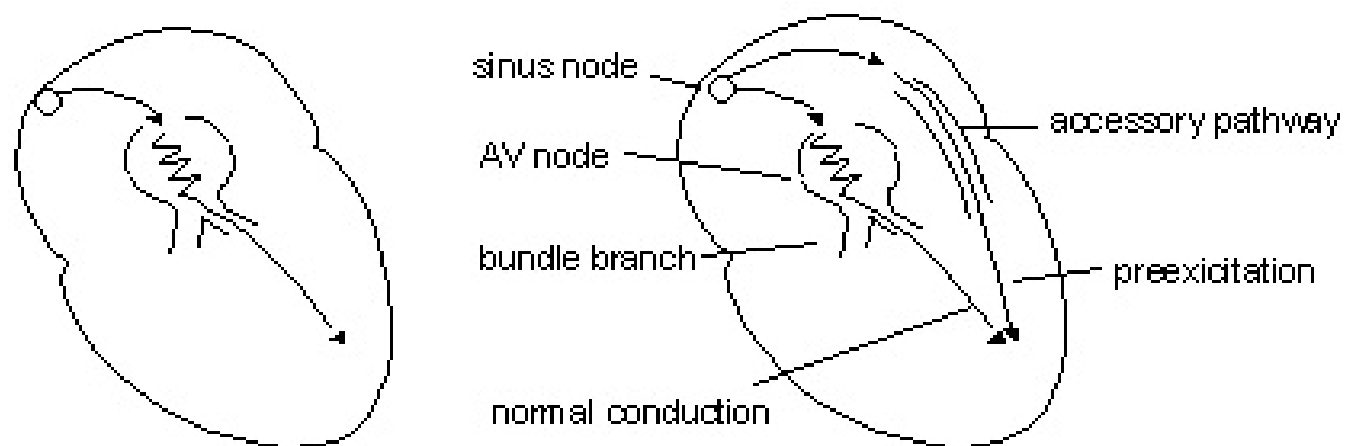

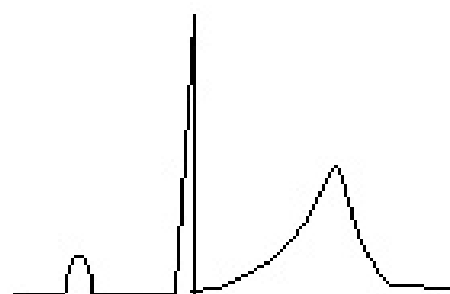

Normal conduction

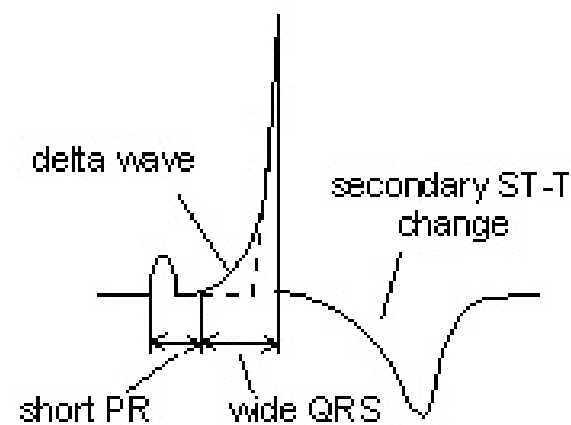

Preexcitation



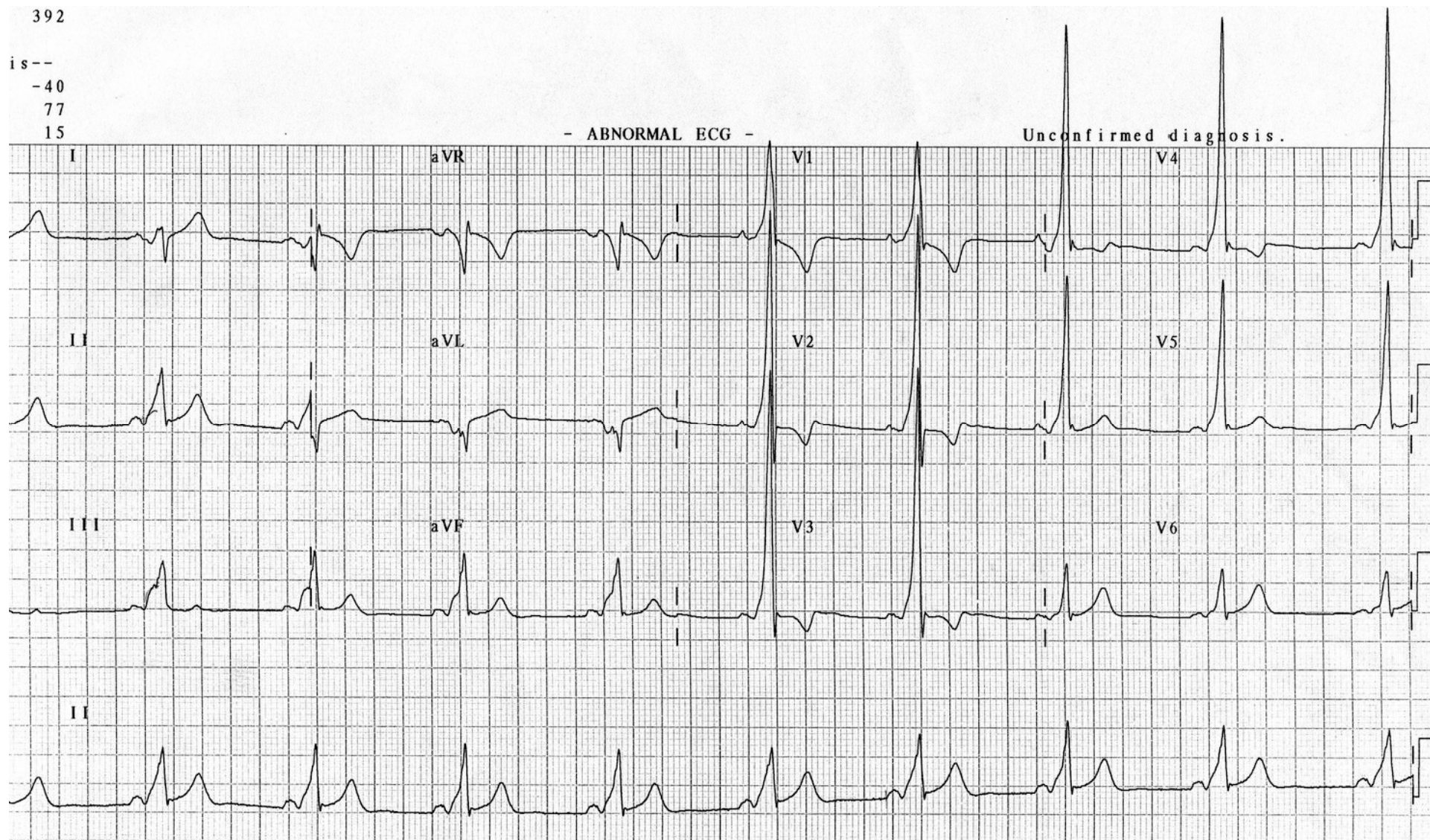

A-típusú WPW (bal oldali Kent, JK hypertrophia szerű kép)

B-típusú WPW, Jobb oldali Kent-nyaláb, BK hypertrophia képe

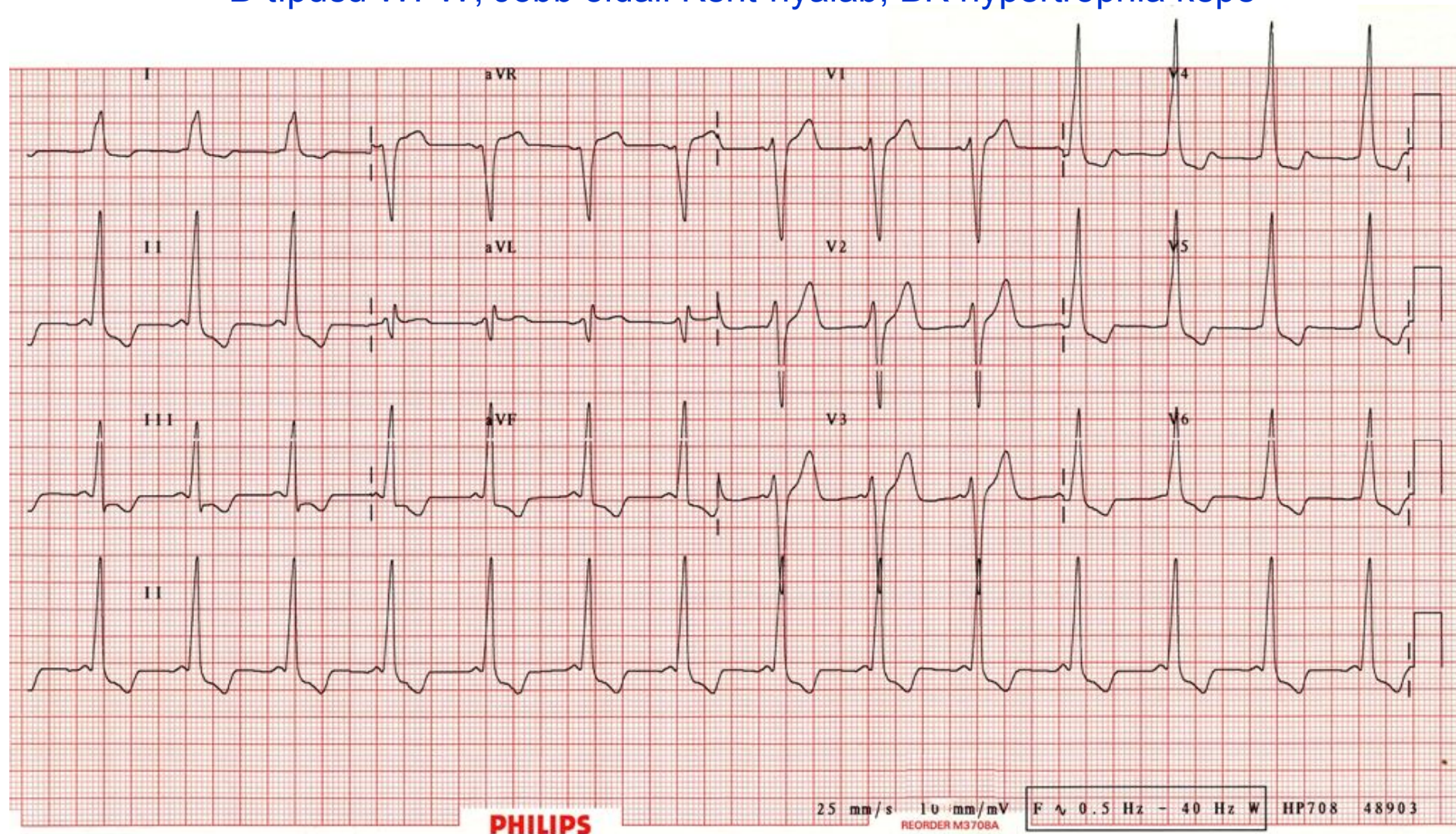

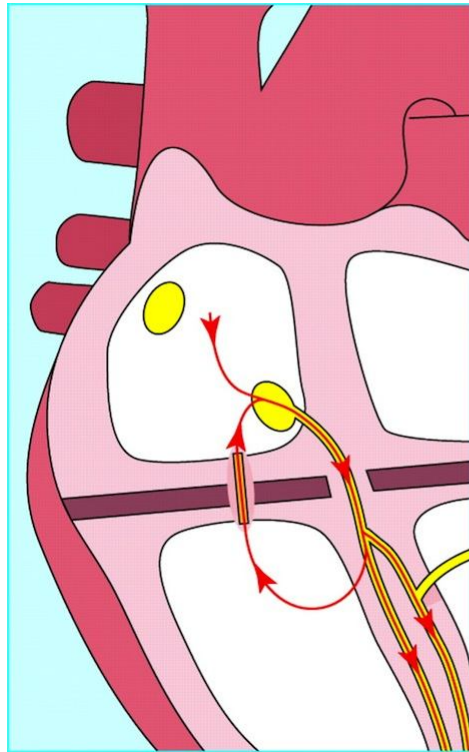

Orthodromic



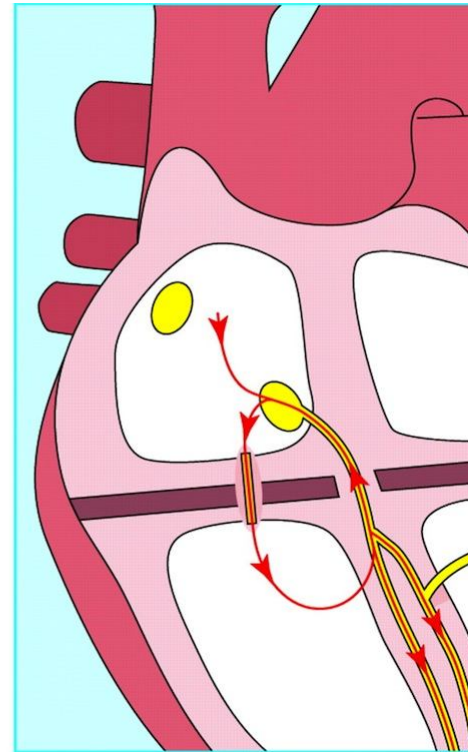

antidromic



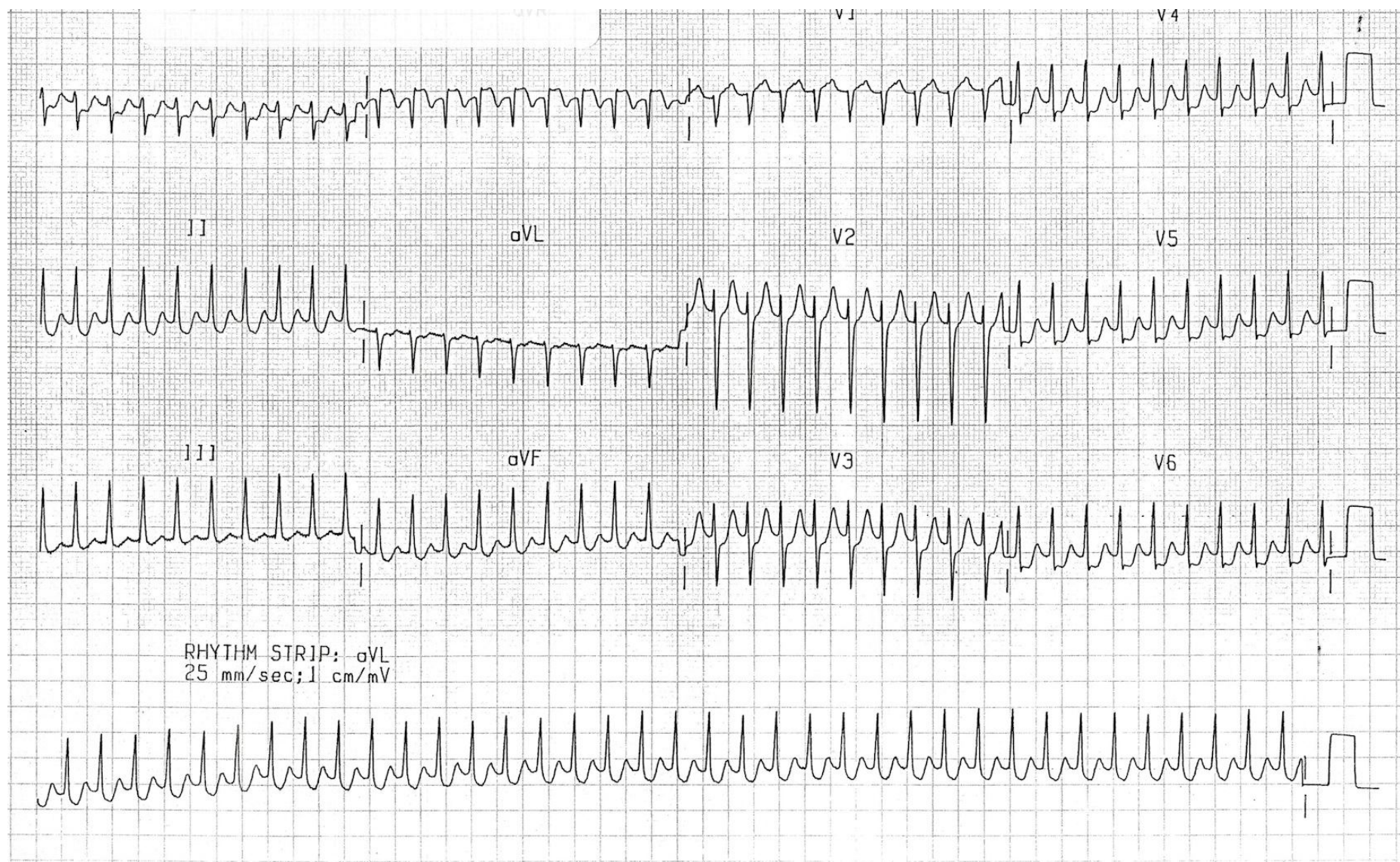

AVRT- orthodrom WPW-ben, keskeny QRS

133

Unconfirmed Diagnosis

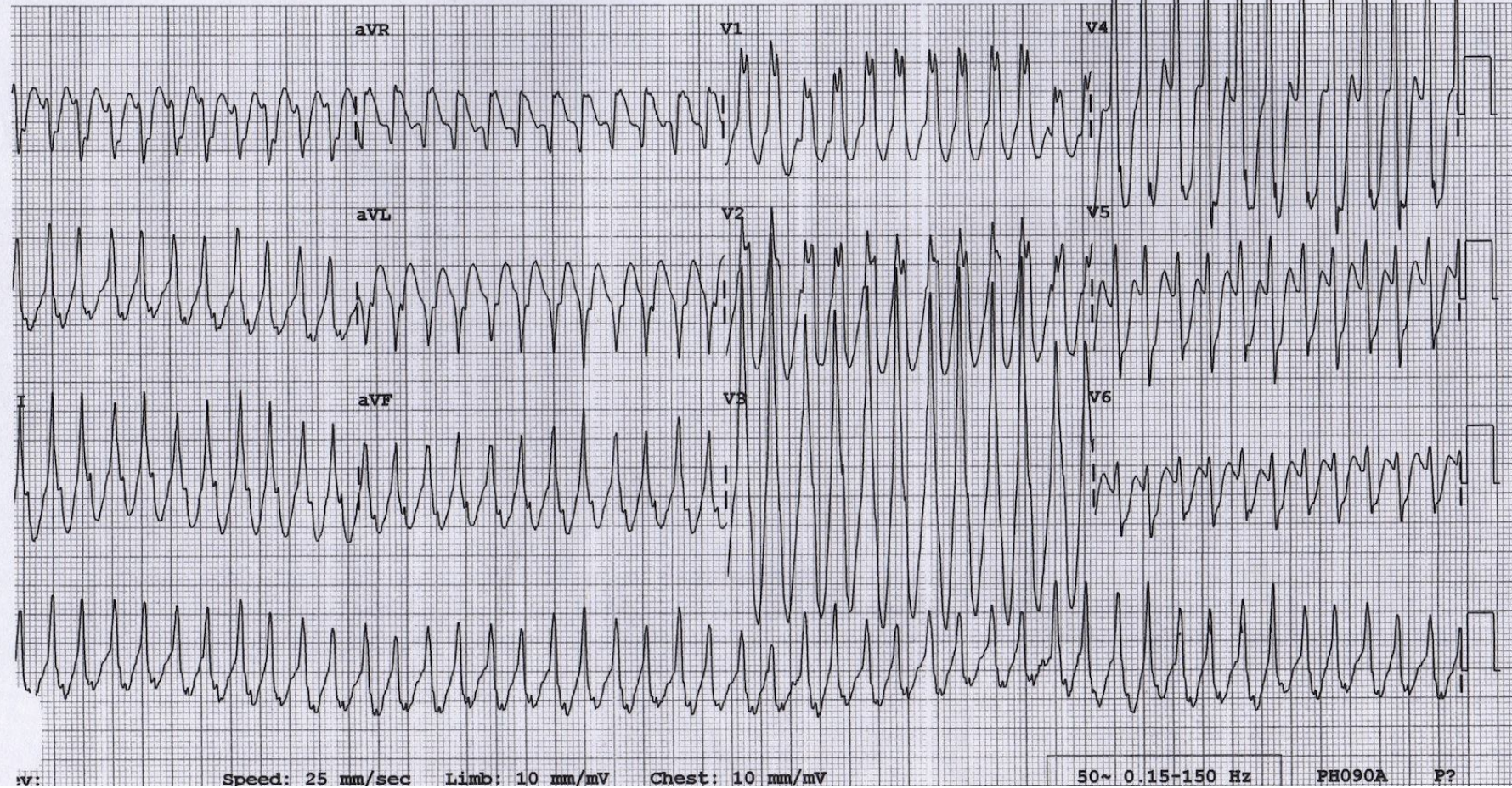

AVRT- antidrom WPW, széles QRS



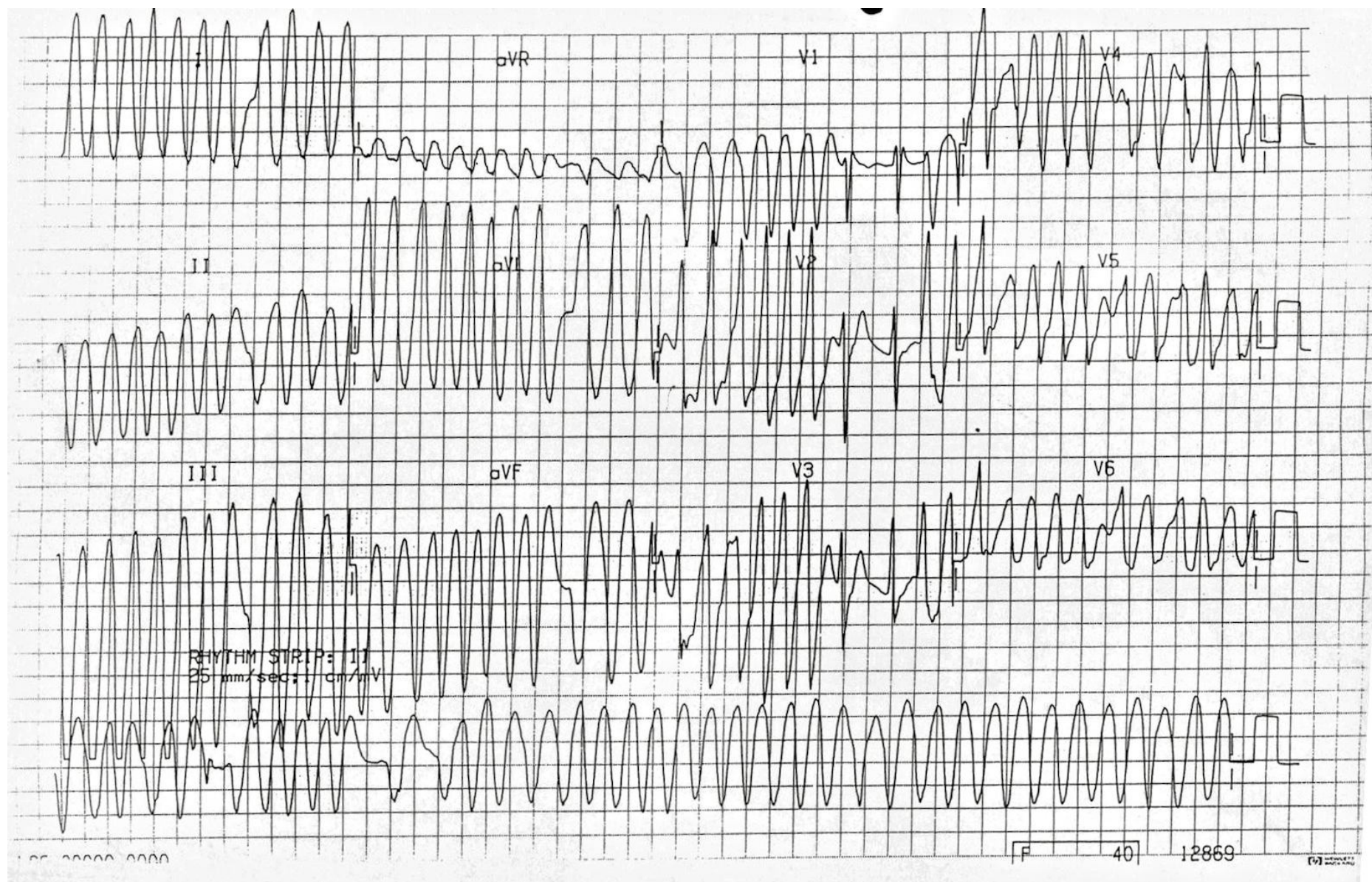

Antidrom WPW-ben FBI tachycardia, fast, broad, irregular, **NEM TORSADES !!!!**

Torsades de Pointes



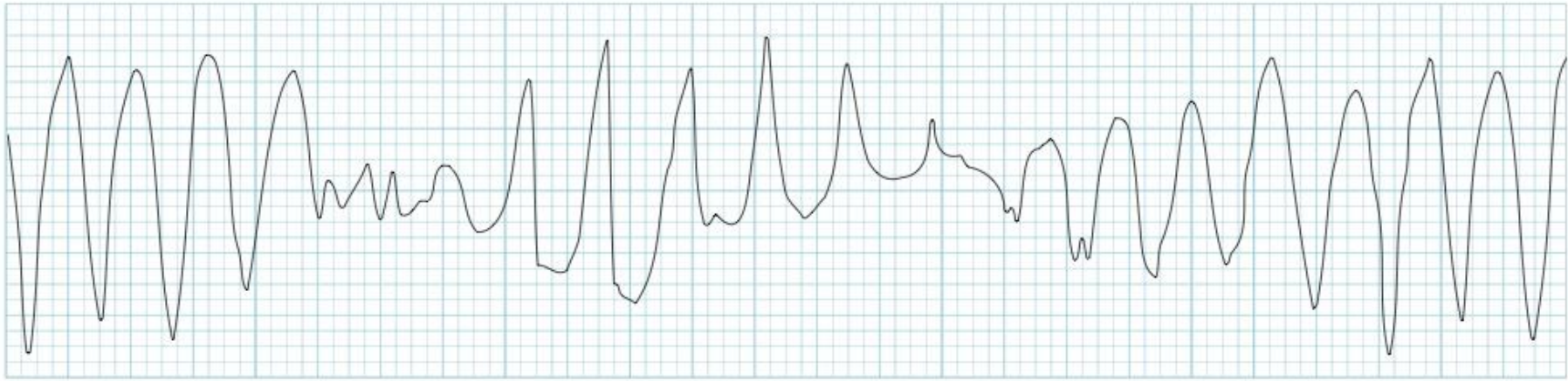

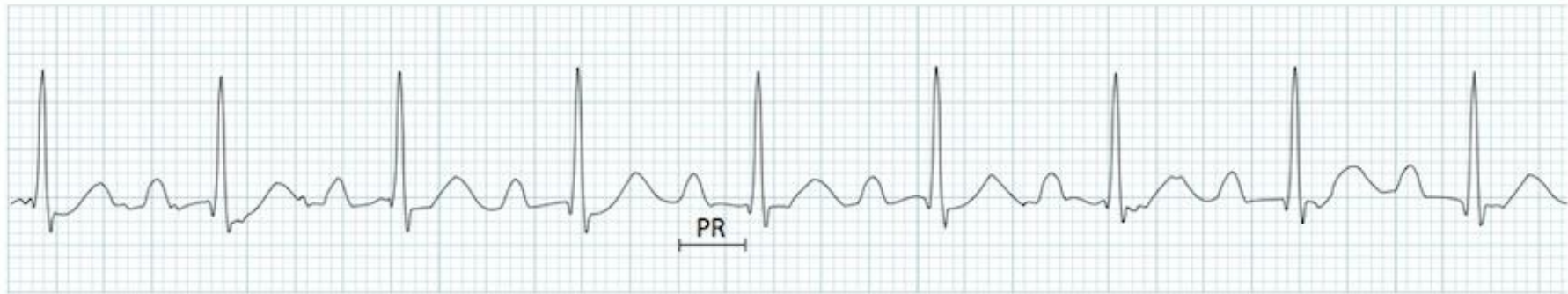

I. Fokú AV blokk

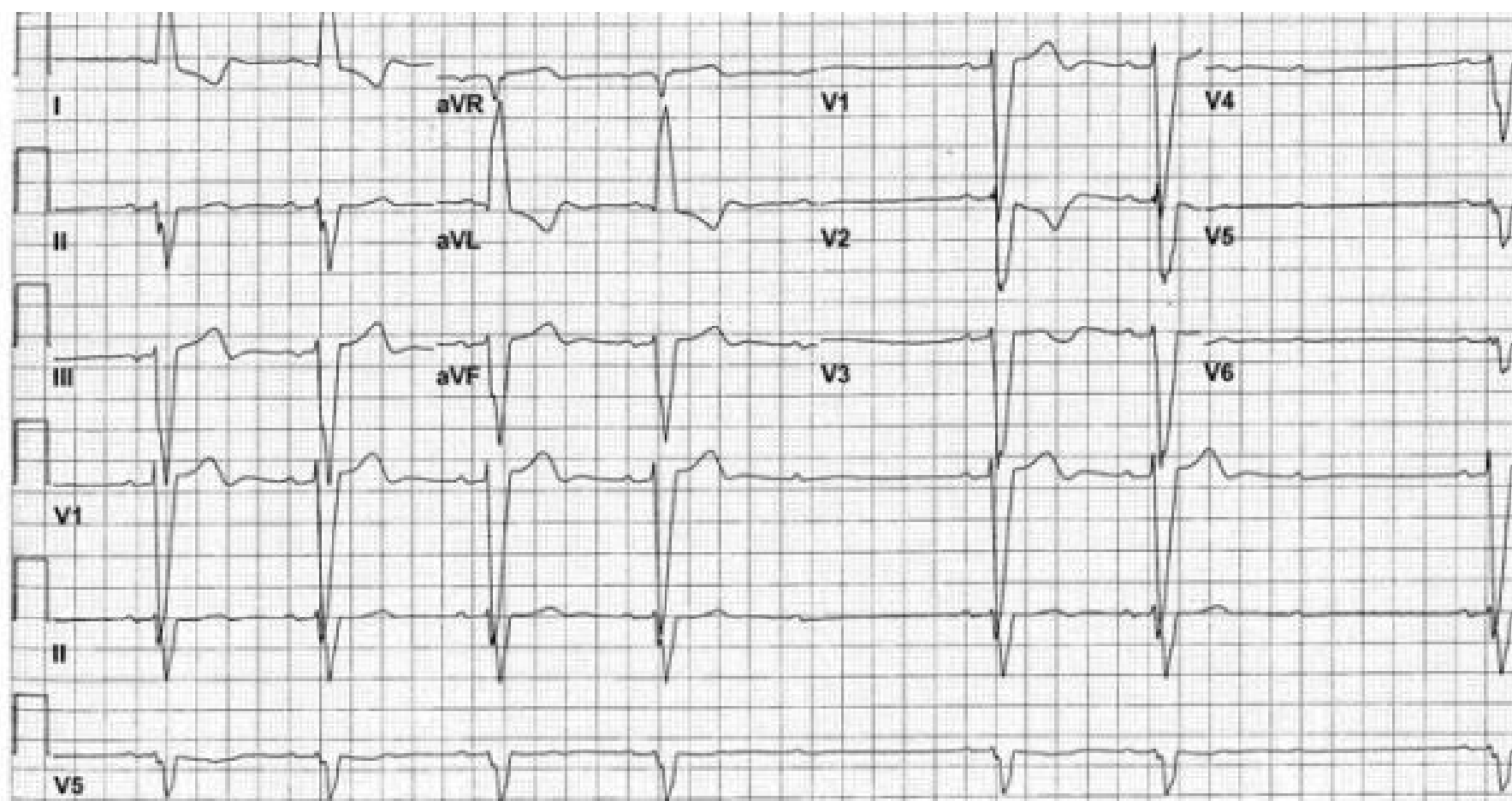

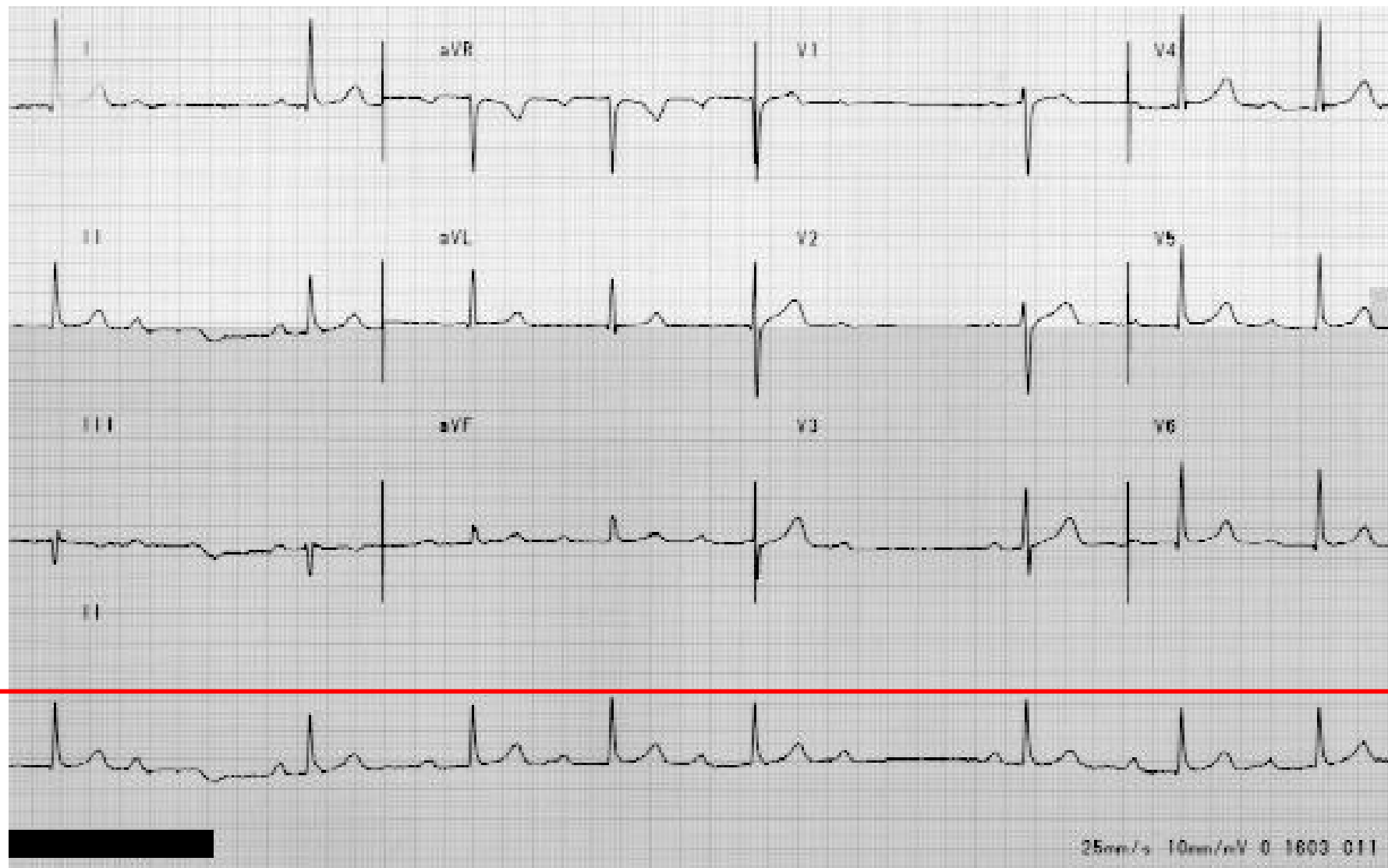

Mobitz I AVB



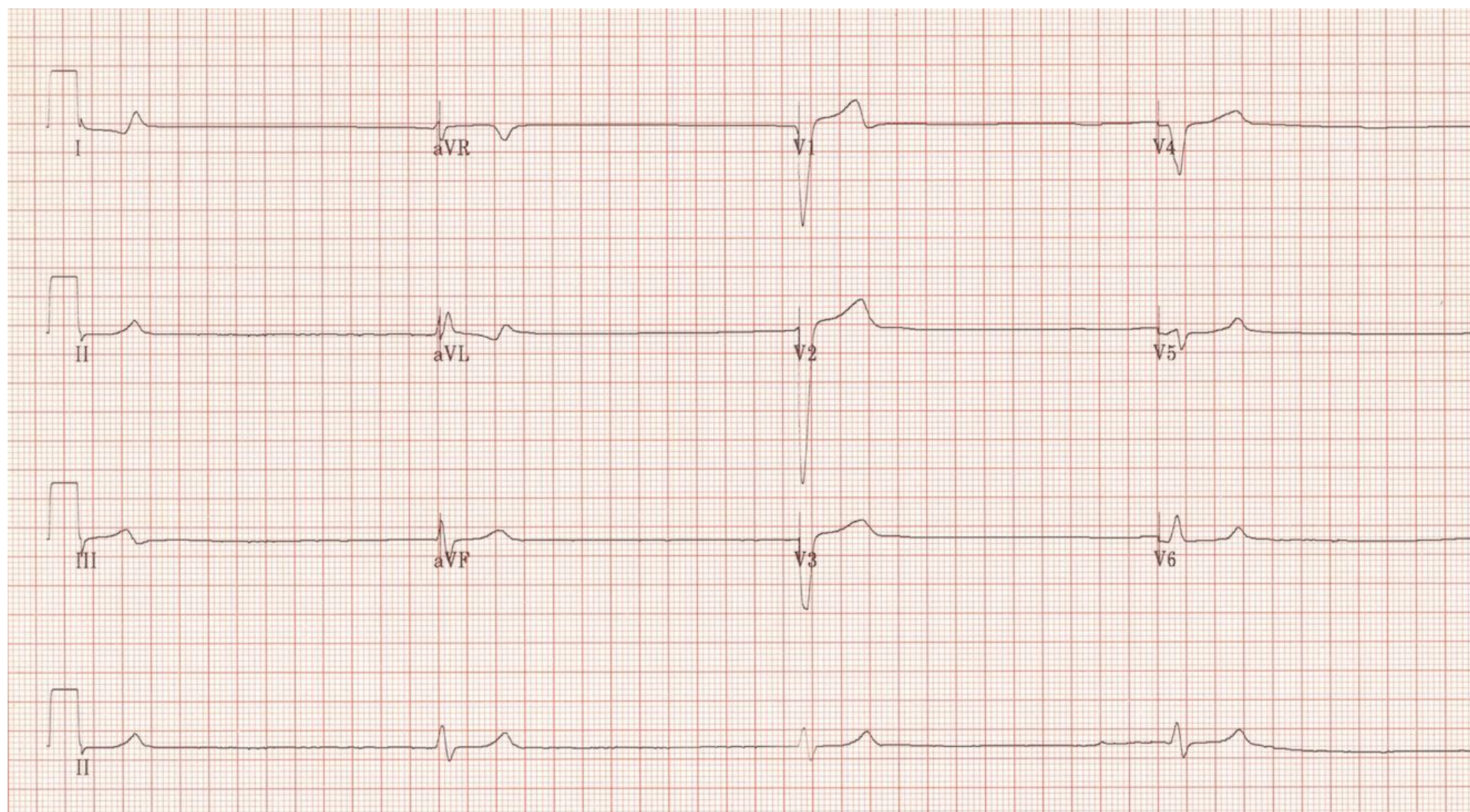

Kamrai pólritmus (f=24)

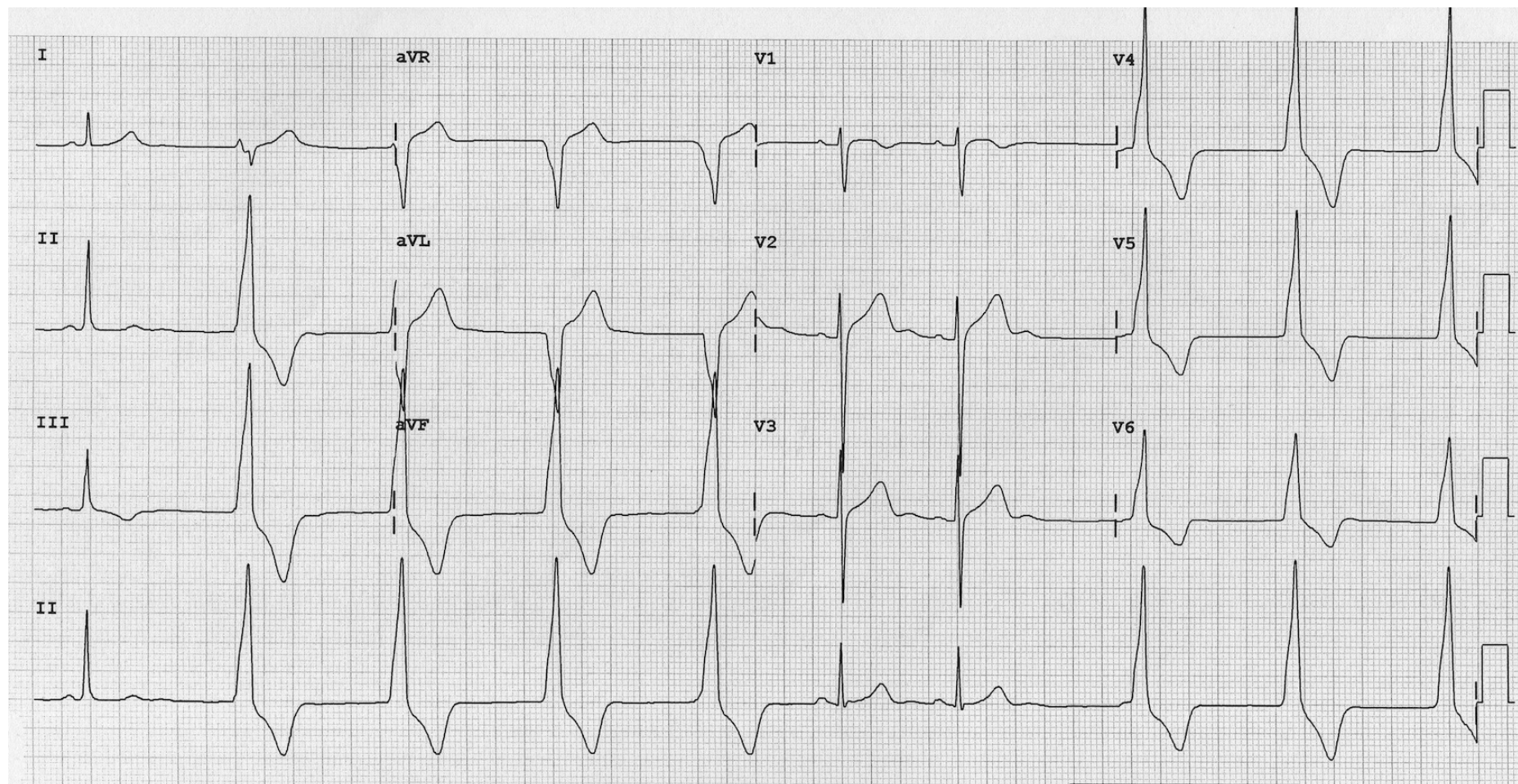

Akcelerált idioventricularis ritmus +2 sinus ütés



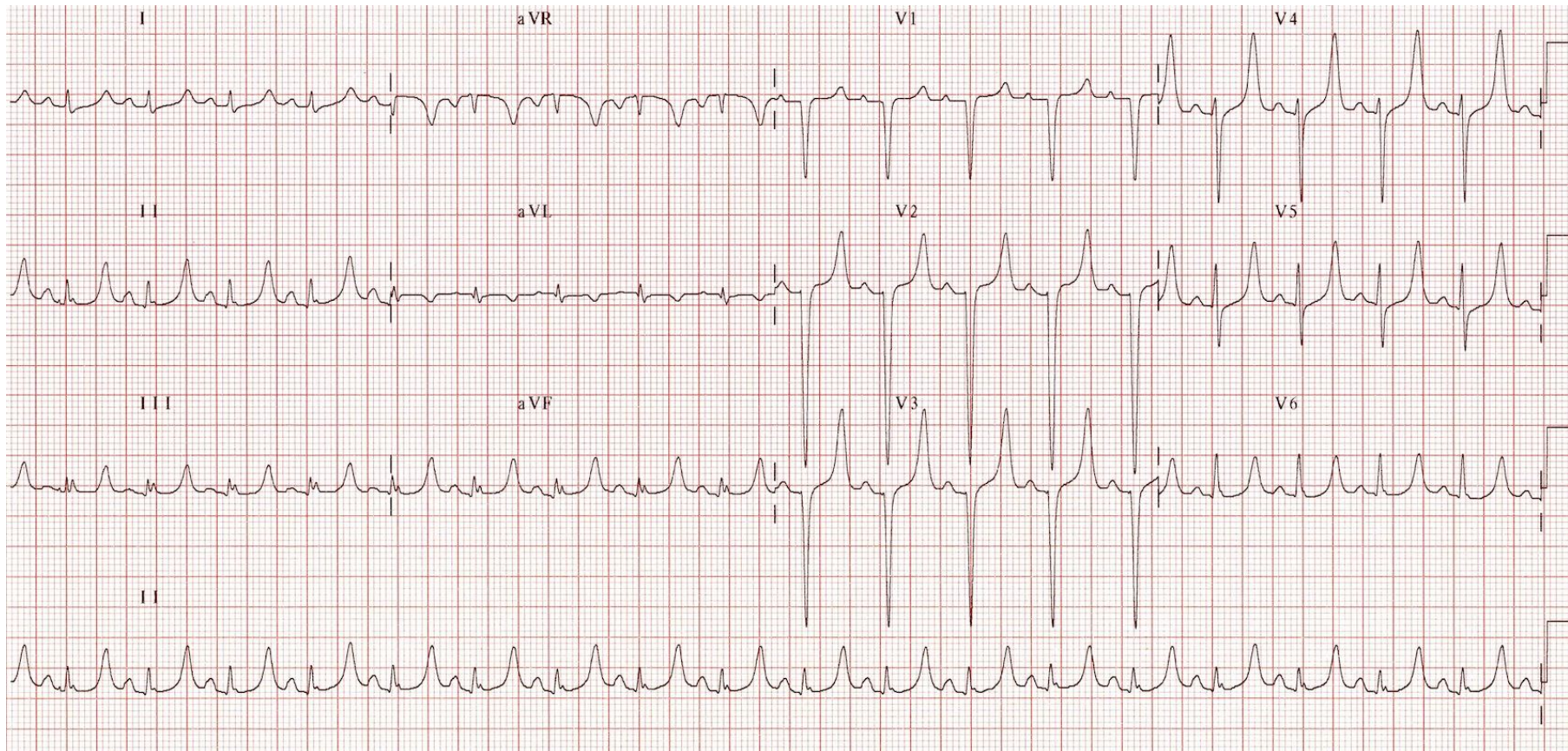

hyper K



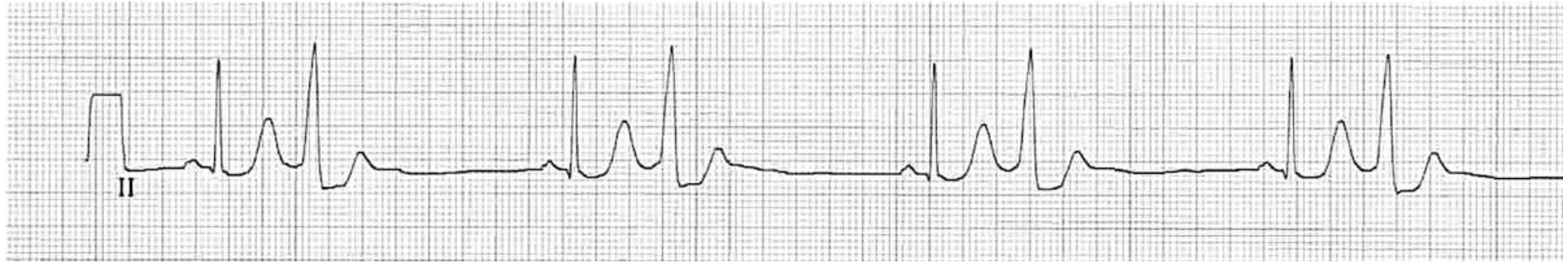

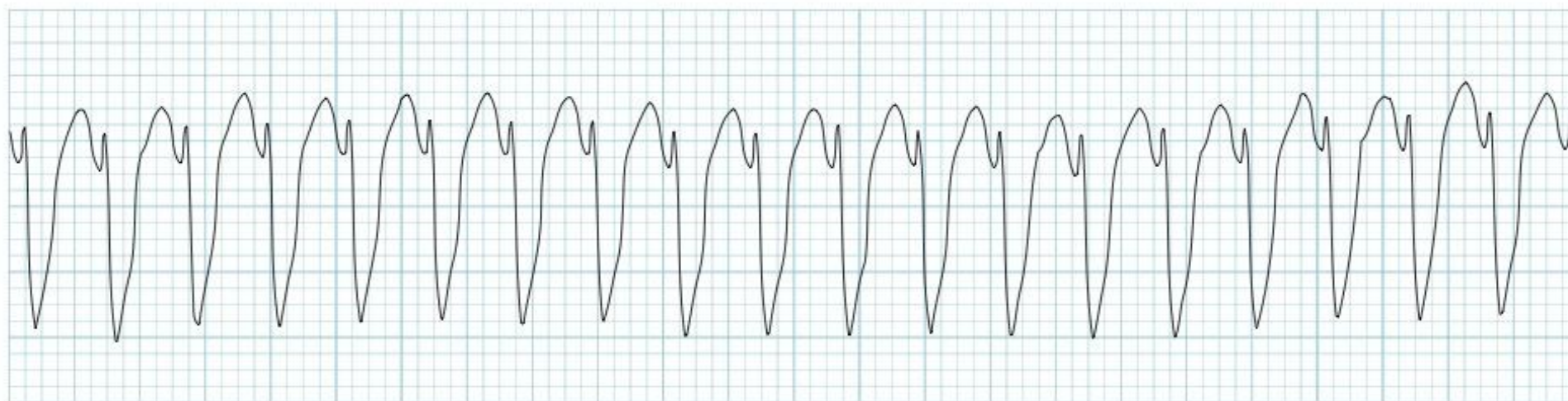

VT

komplett JTSZB

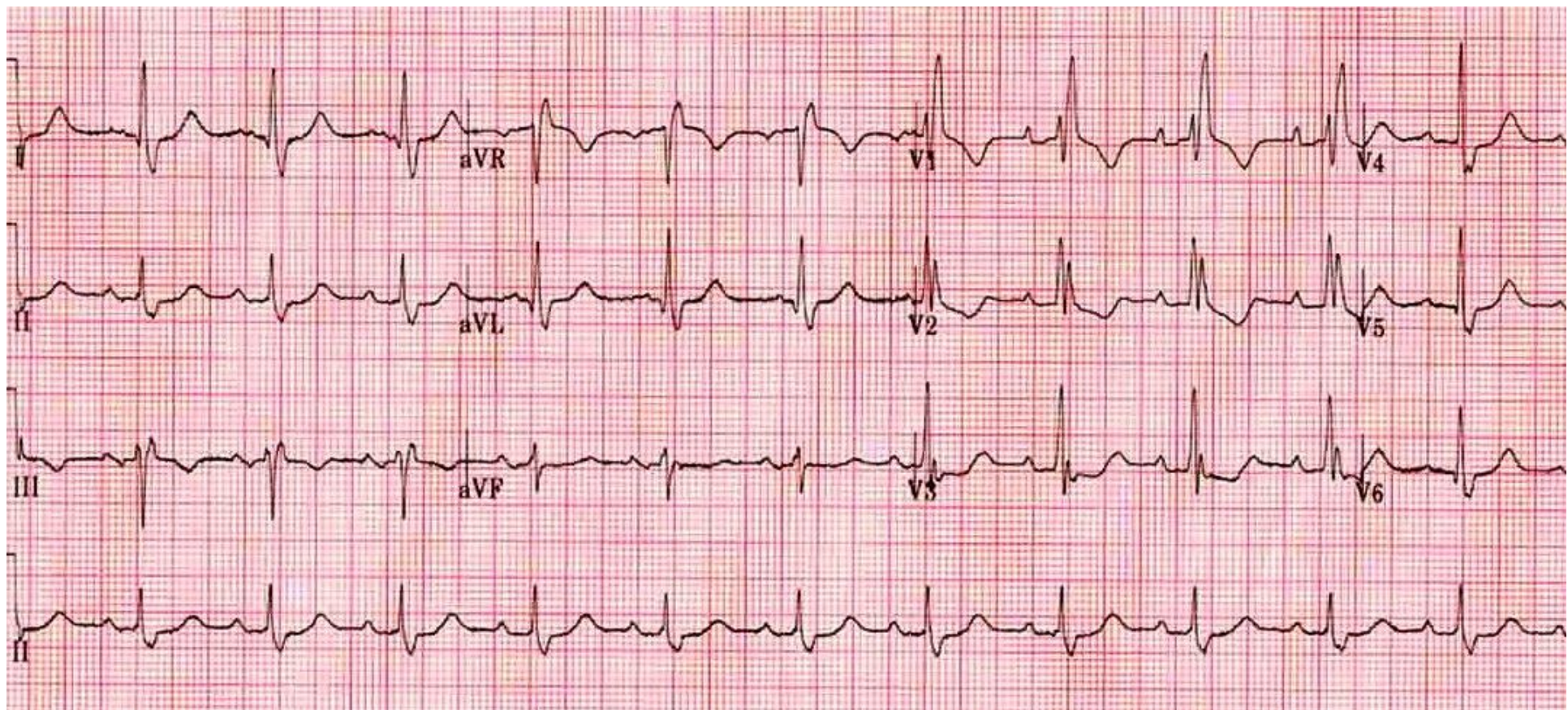

Komplett BTSZB



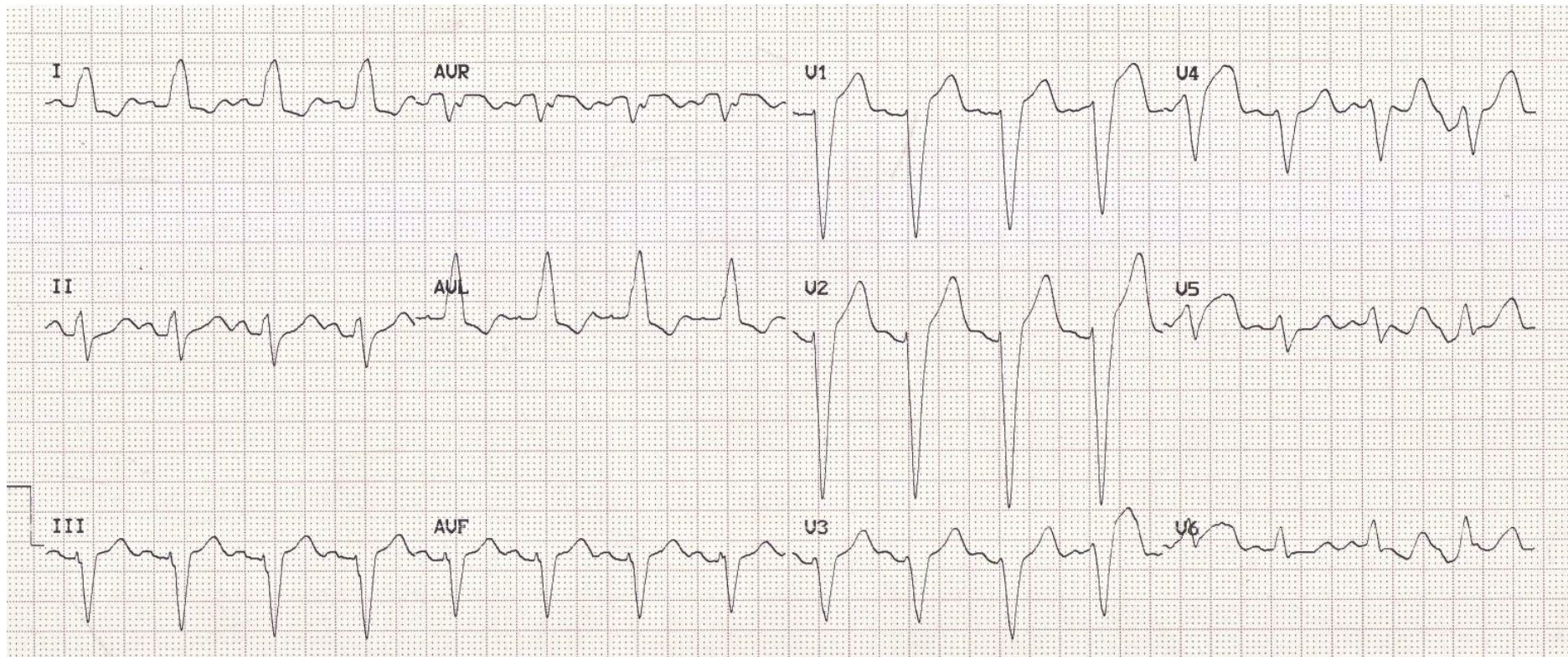

Inkomplett JTSZB

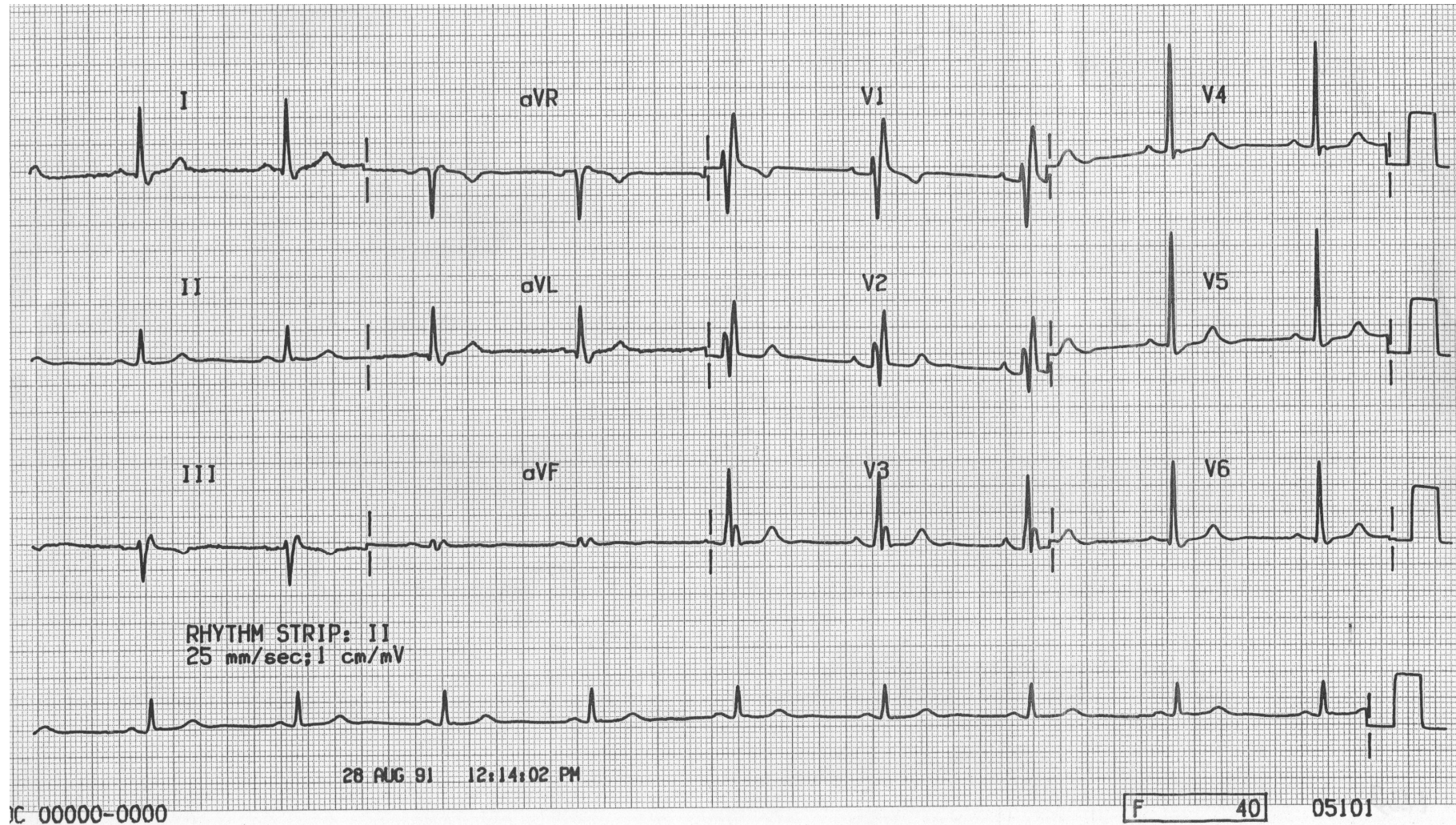

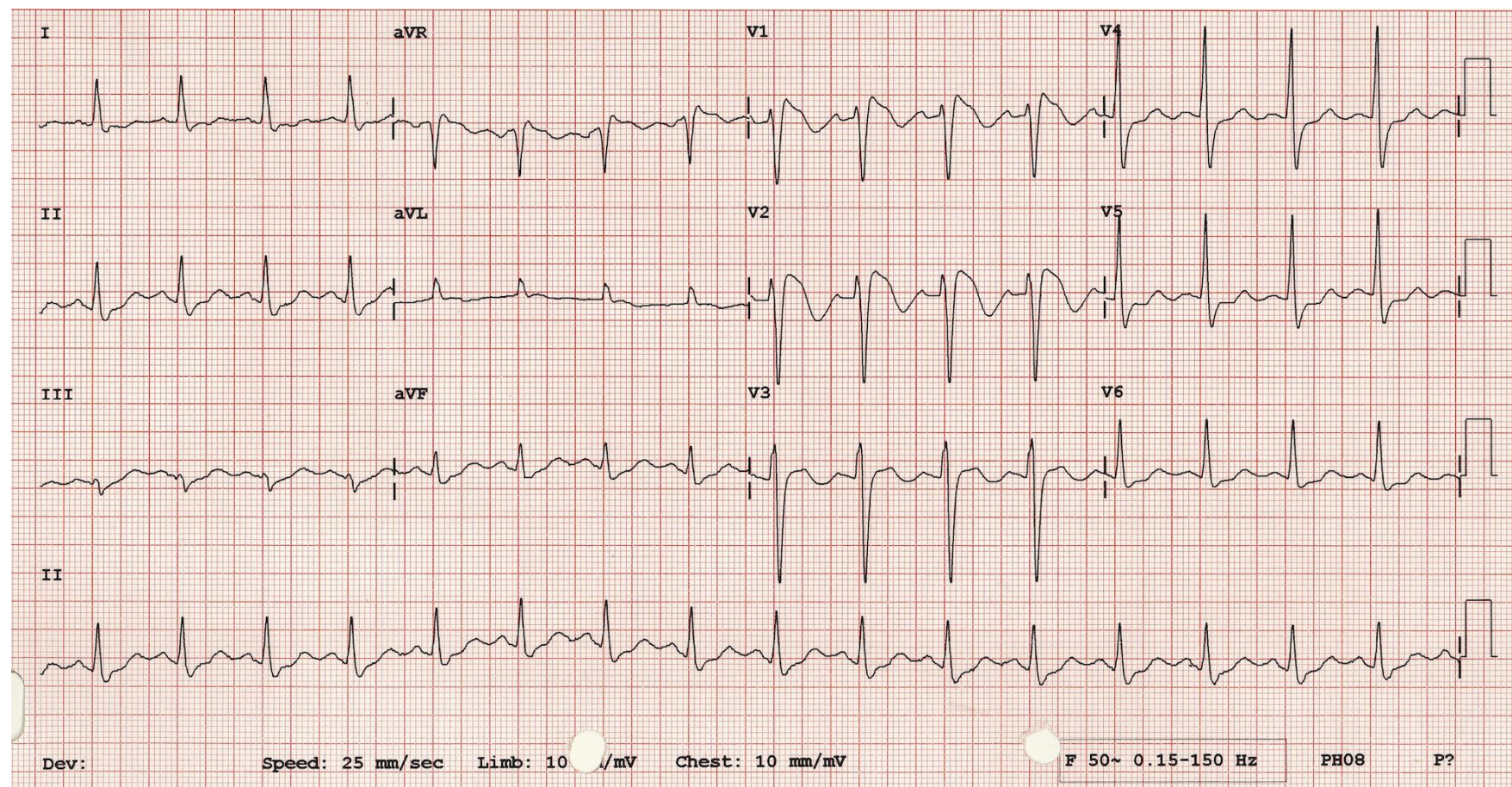

Brugada-sy, V1-2 depresszáló (lónyeregszerű) ST-elev,
inkomplett JTSZB, negatív T

BTSZB

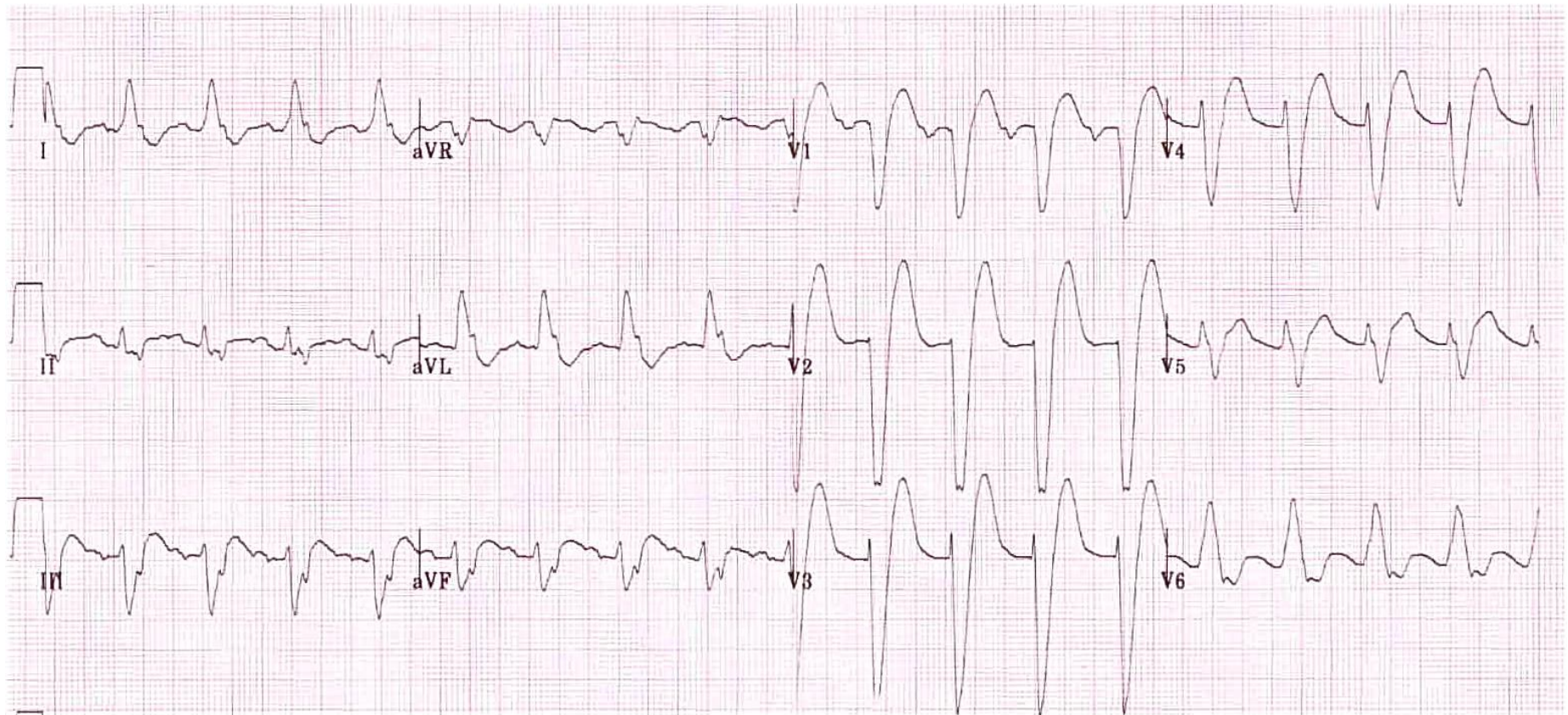

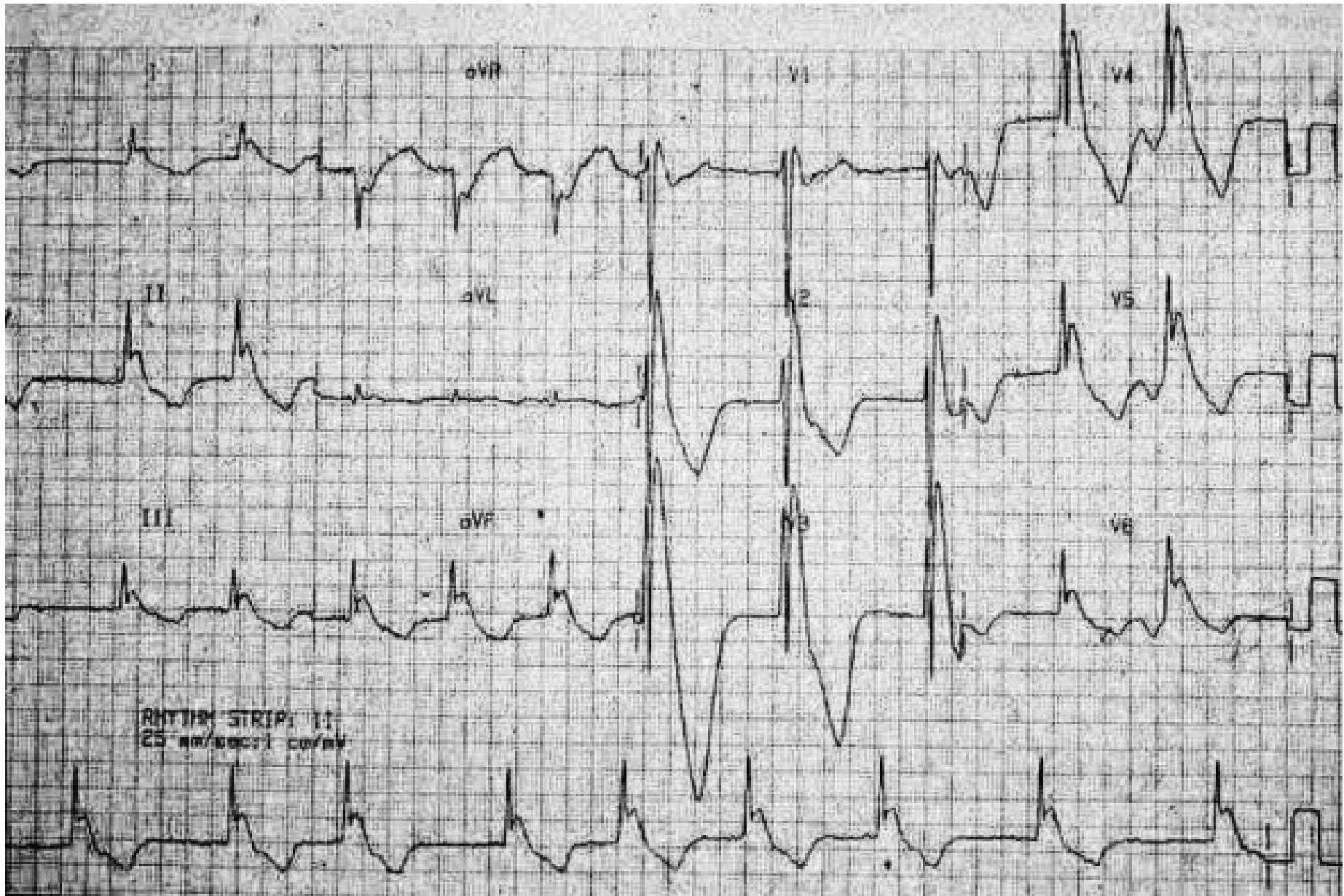

Osborn (J-) hullám, hipotermiában







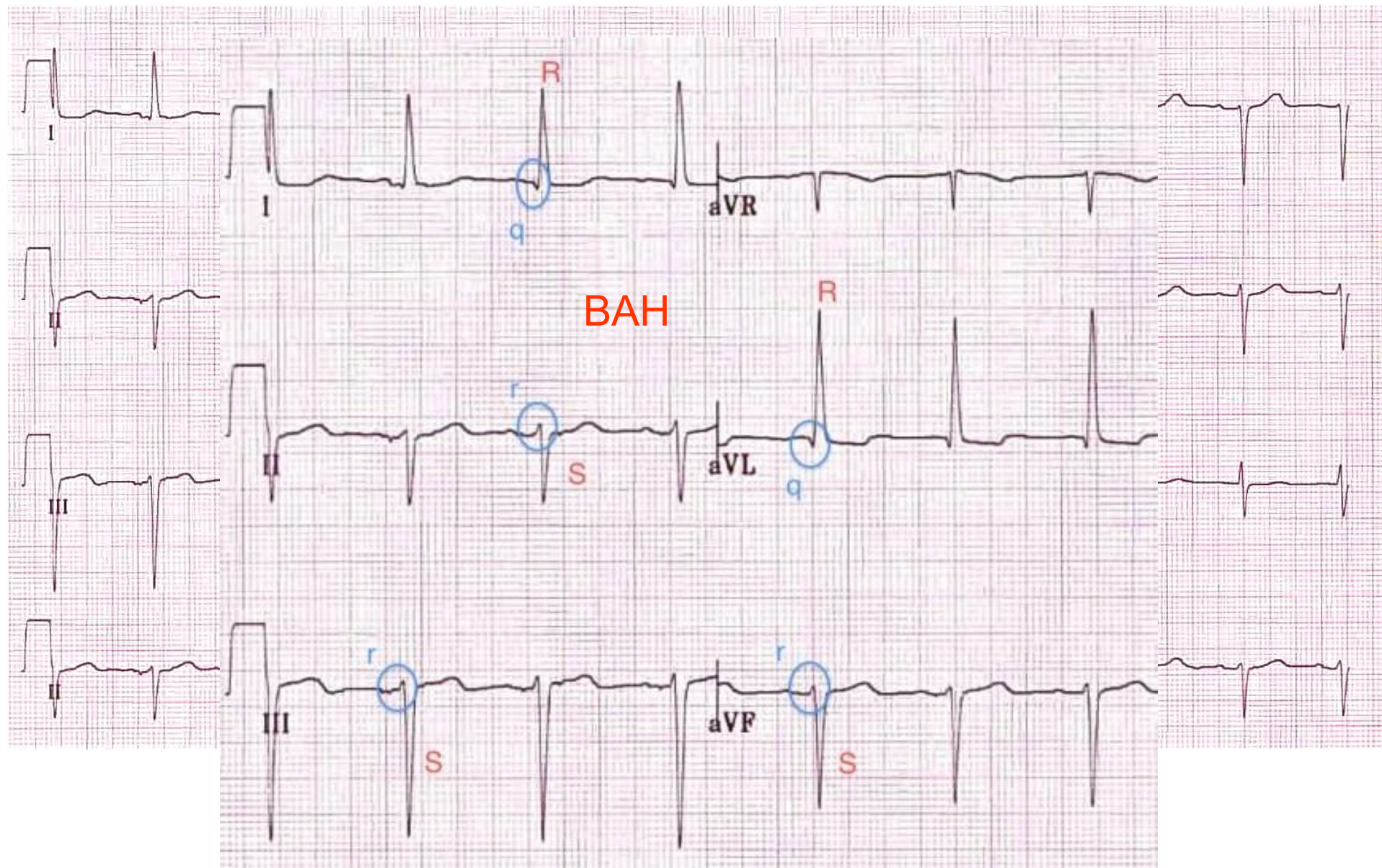

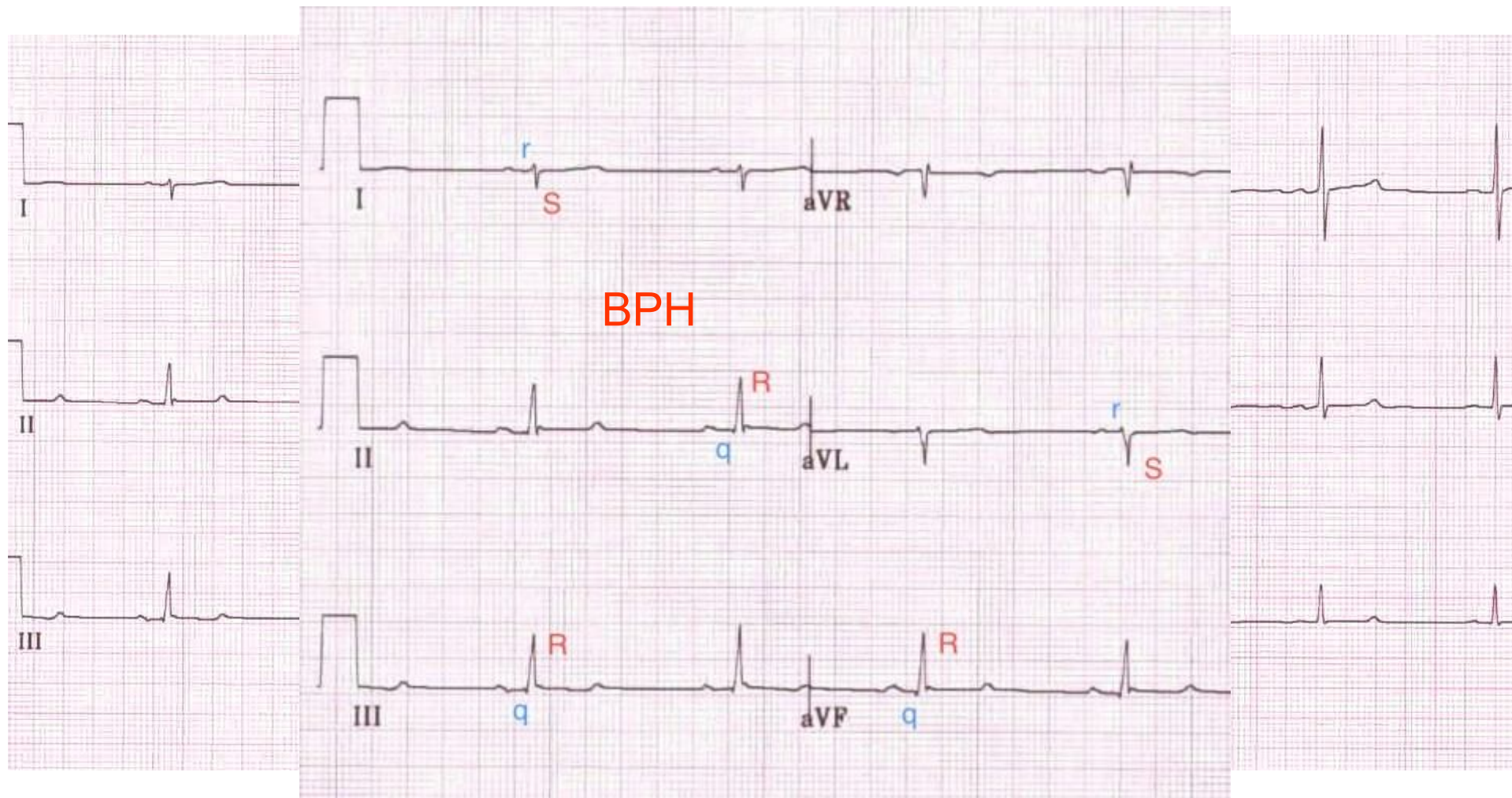

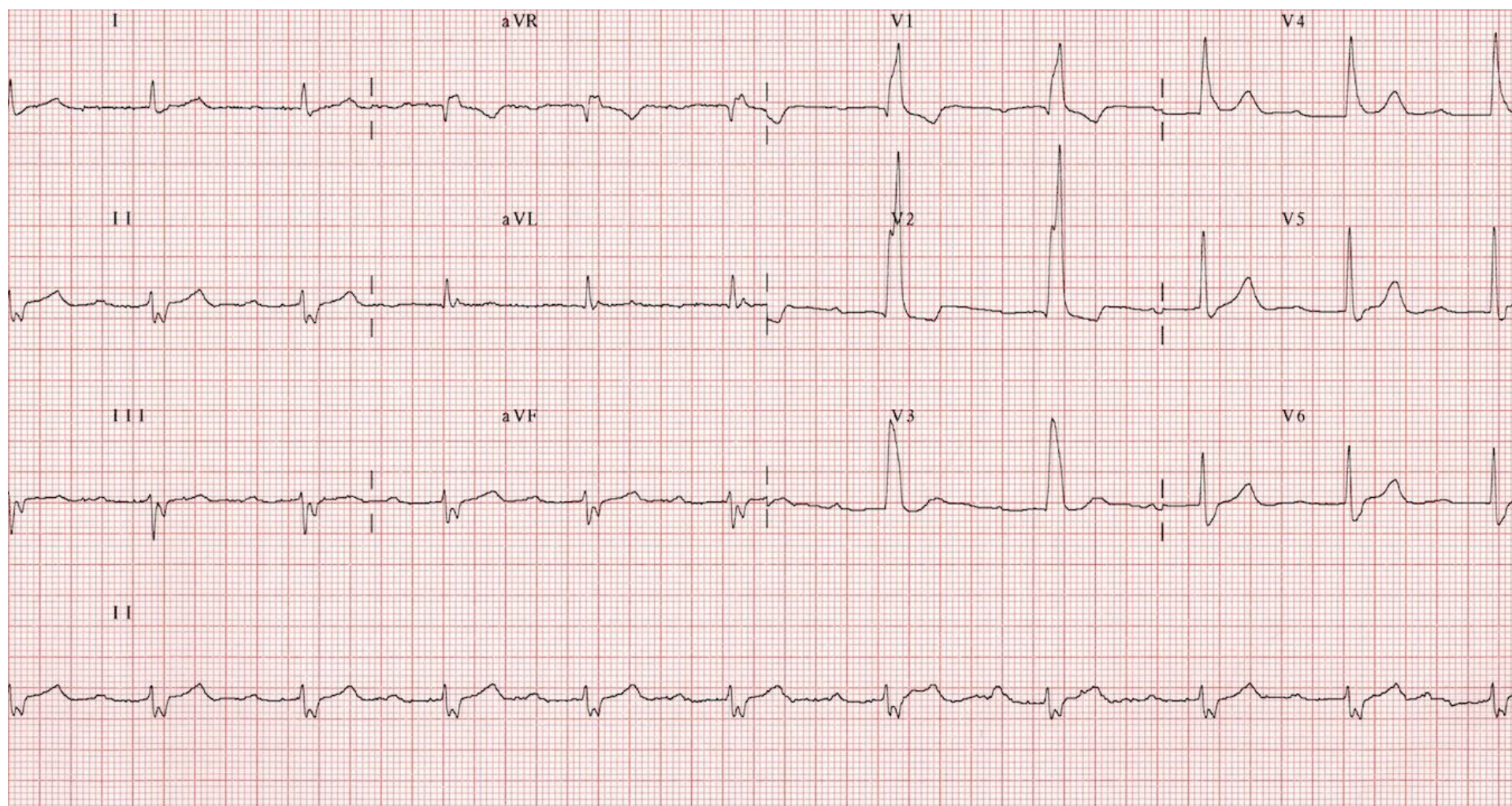

Trifascicularis blokk (I. AV, BAH, JTSZB)



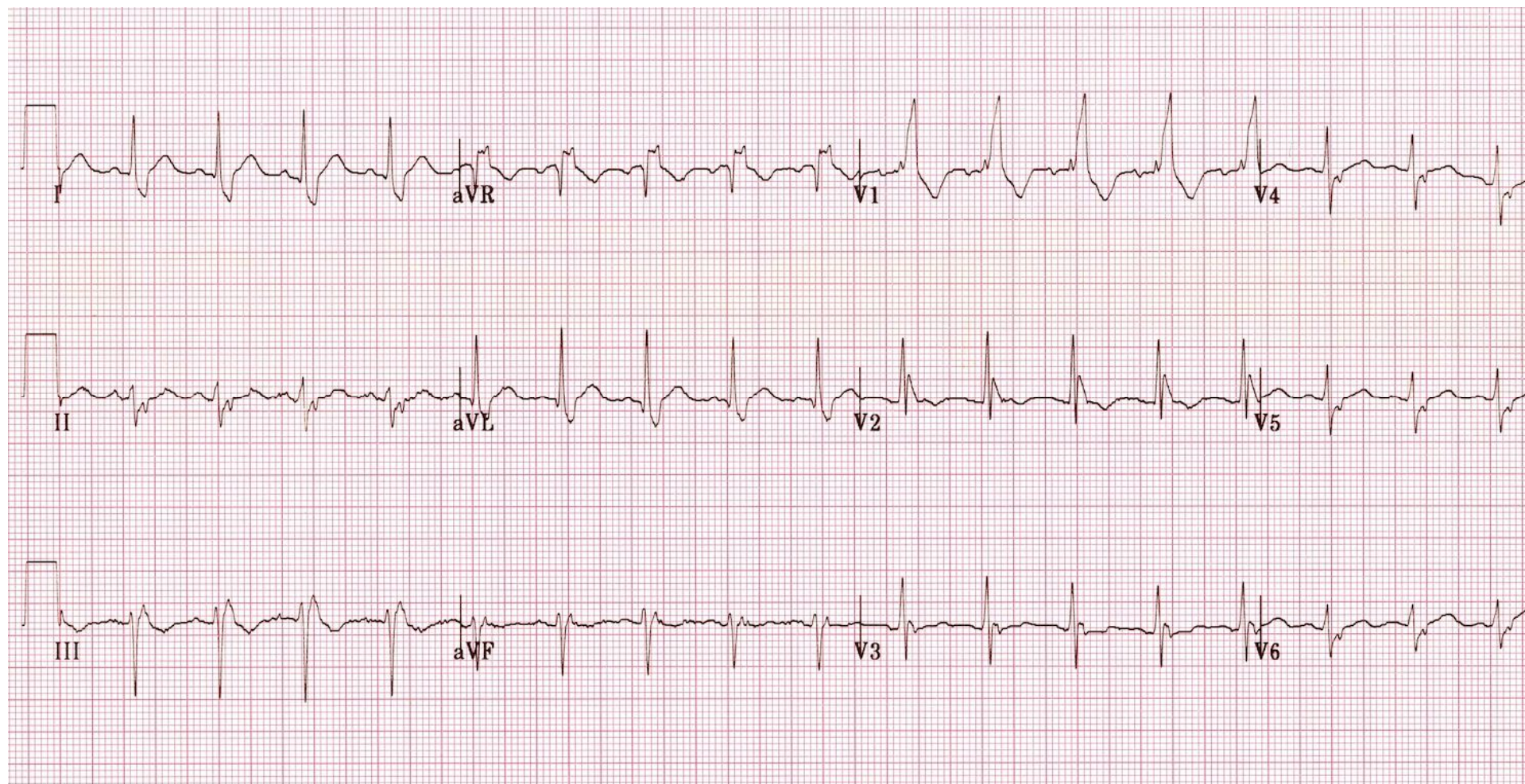

Lenegre-sy BAH+JTSZB

<http://lifeinthefastlane.com/ecg-library/>